

Clinical Quiz

Dr Stephen Child, MD, FRACP, FRCP(C)
General and Respiratory Physician
Director of Clinical Training
Auckland District Health Board





How many medals did New Zealand win at the Beijing 2008 Olympic Games?

- 13
- 11
- 9
- 7



When taking a BP, the best arm position is;

- Arm horizontal
- Upper at 45 with lower horizontal
- Upper dependent with lower horizontal
- Arm dependent





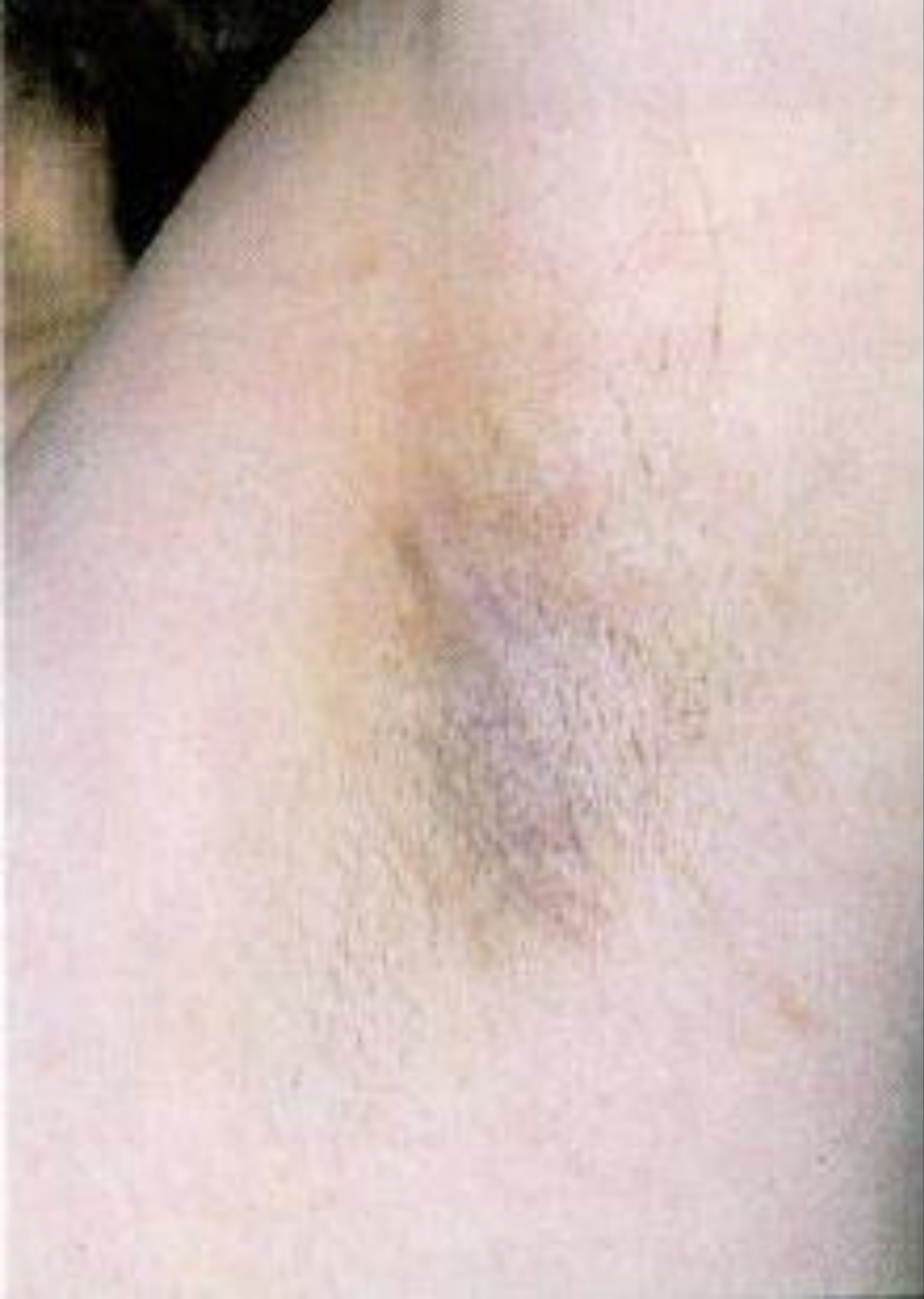

What should be suspected as the cause of this non-obese patient's iron deficiency anaemia?

1. Diabetes
2. Lymphoma
3. Adenocarcinoma
4. Celiac disease
5. Addison's disease



What is the rash on this young girls face?

- Impetigo
- Erythema marginatum
- Erysipelas
- Erythema multiforme



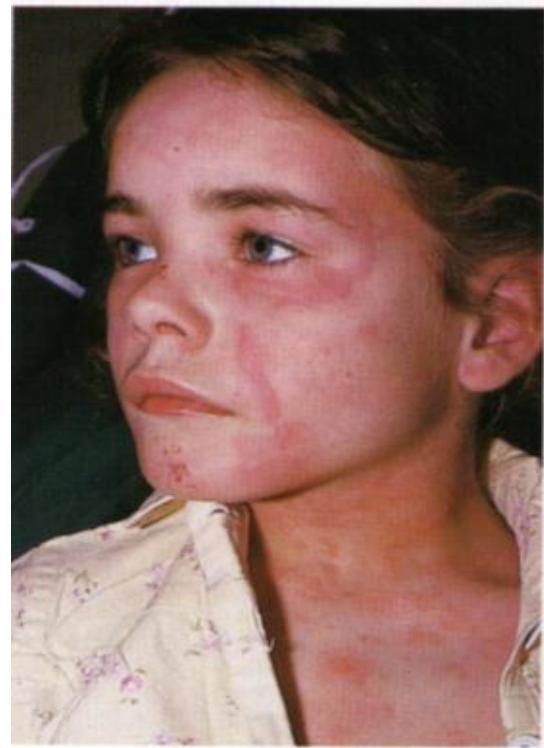

Which of the following is not a recognised side effect of phenytoin?

- Ataxia
- Lymphadenopathy
- Gingival hypertrophy
- Supraventricular tachycardia





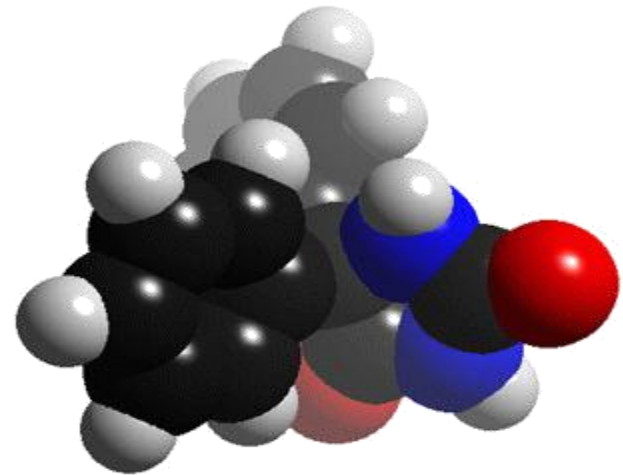

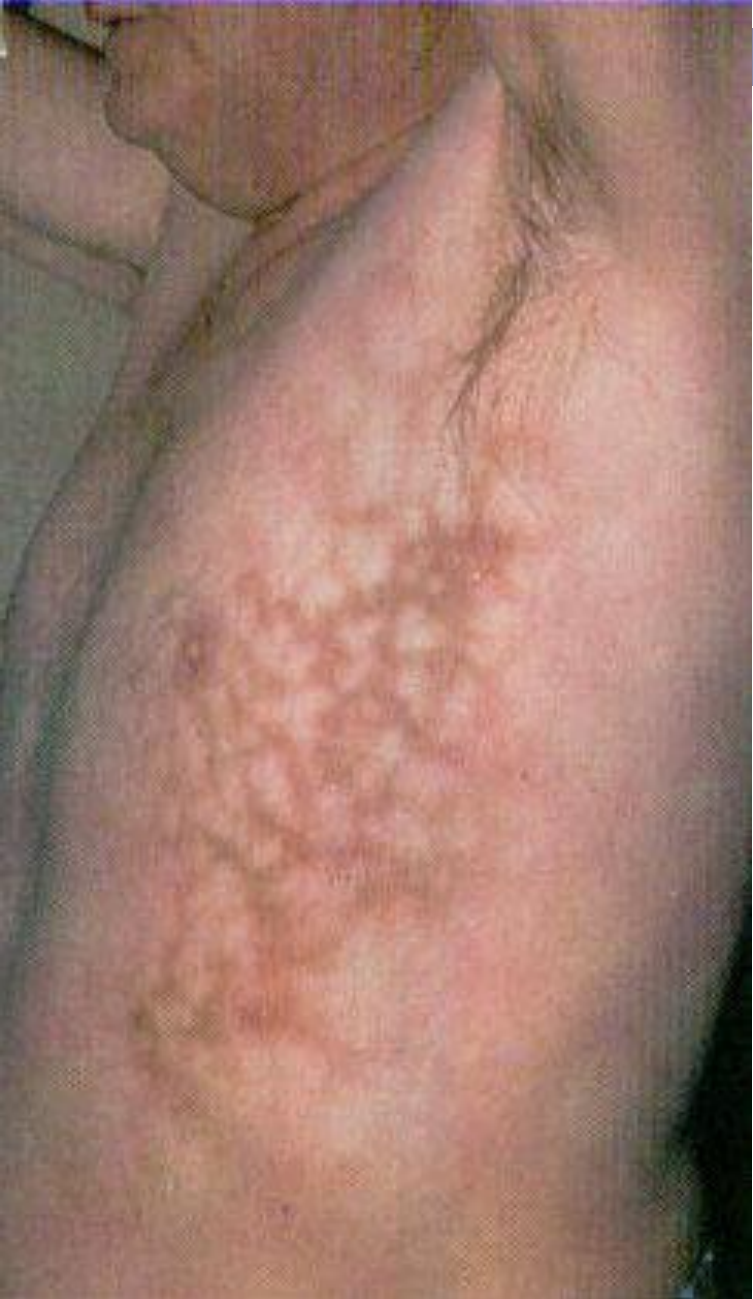

This patient complains of long-standing left sided chest pain.

What name is given to the skin abnormality seen and what is its cause ?

1. Livedo reticularis from SLE
2. Radiation induced skin damage
3. Malignant infiltration from mesothelioma
4. Acanthosis nigraicans from Diabetes
5. Erythema ab igne from heat



King George III is reputed to have suffered from.....?

- Syphilis
- Porphyria
- Plague
- Haemophilia



Which of the following is not a bronchodilator ?

- Salmeterol
- Formoterol
- Tiotropium
- Theophylline
- Sodium Cromoglycolate



Which of the following bacterial infections gives a positive urinary nitrites test?

- Staphylococcus
- Enterobacteriaceae
- Enterococcus
- Pseudomonas



Sir William Osler was born in which country?

- Australia
- Britain
- Canada
- USA



Clinical findings in this woman are consistent with:

- Myasthenia gravis
- Myotonia dystrophica
- Horner's syndrome
- Syphilis





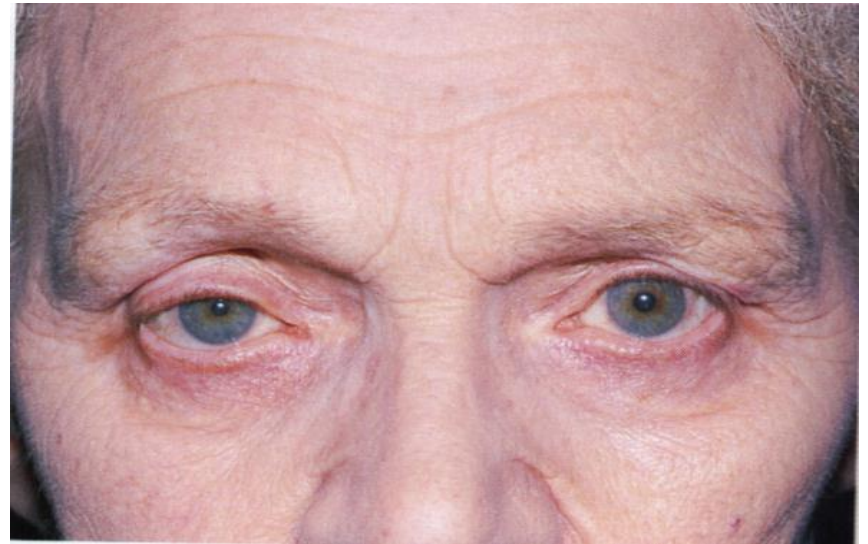

What is the largest web footed bird?

- Albatross
- Empire Penguins
- Ostrich
- American Bald Eagle
- Platypus



Which of the following gives a false positive aldosterone/renin ratio?

- Diuretics
- Calcium channel blockers
- Malignant hypertension
- Beta-blockers



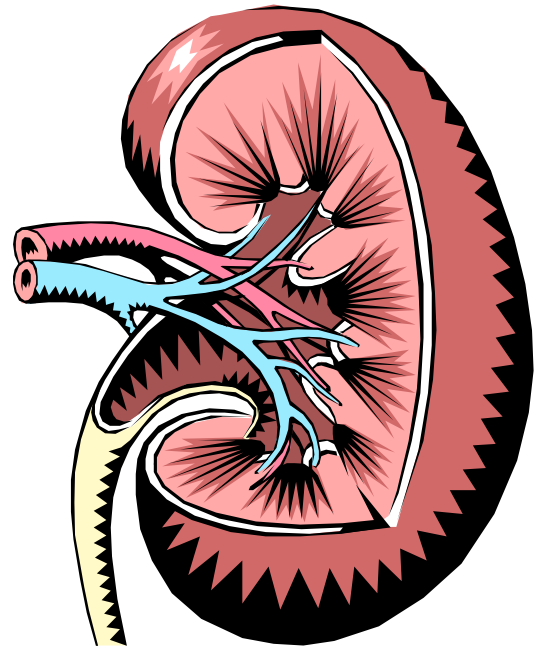

Which Vitamin is not poisonous in overdose?

- Vitamin A
- Vitamin D
- Pyridoxine
- Folic acid





This patient is unable to initiate abduction of the left arm. He is, however, able to maintain abduction of the passively abducted arm, as seen here. What is the diagnosis?

1. Myotonic Dystrophy
2. Erb's Palsy
3. Supraspinatus rupture
4. Wilson's disease
5. Sydenham's Chorea





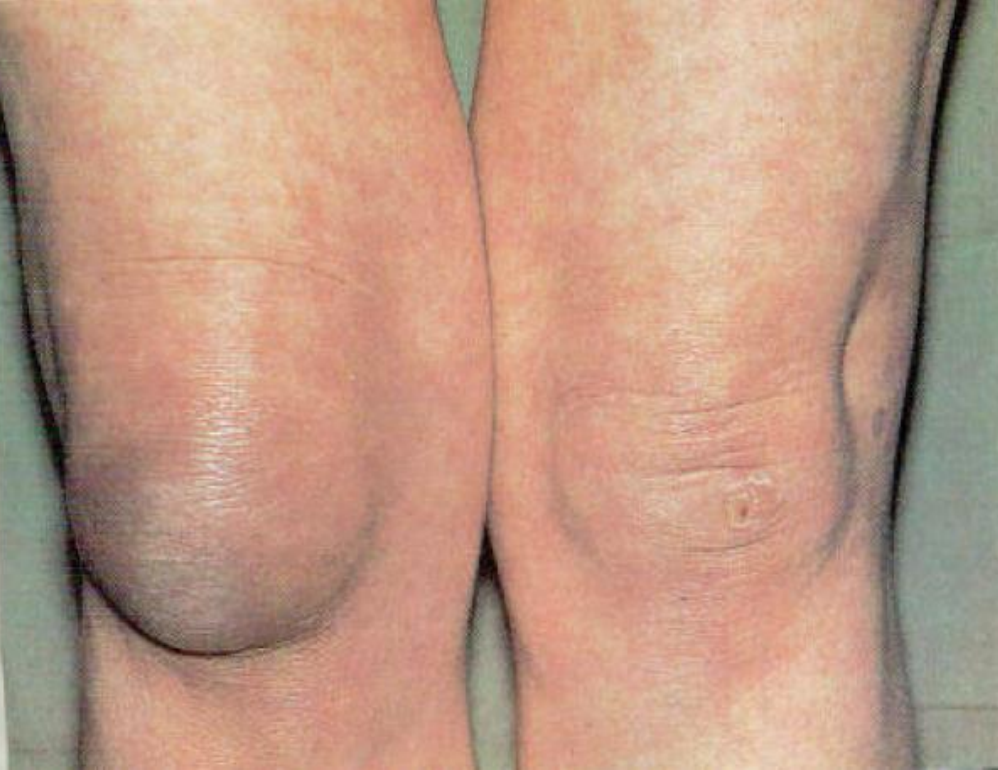

What is the likely cause of this patient's painful knee?

1. Prepatellar bursitis
2. Patella tendon rupture
3. Baker's cyst
4. MCL tear
5. Abscess/Cellulitis





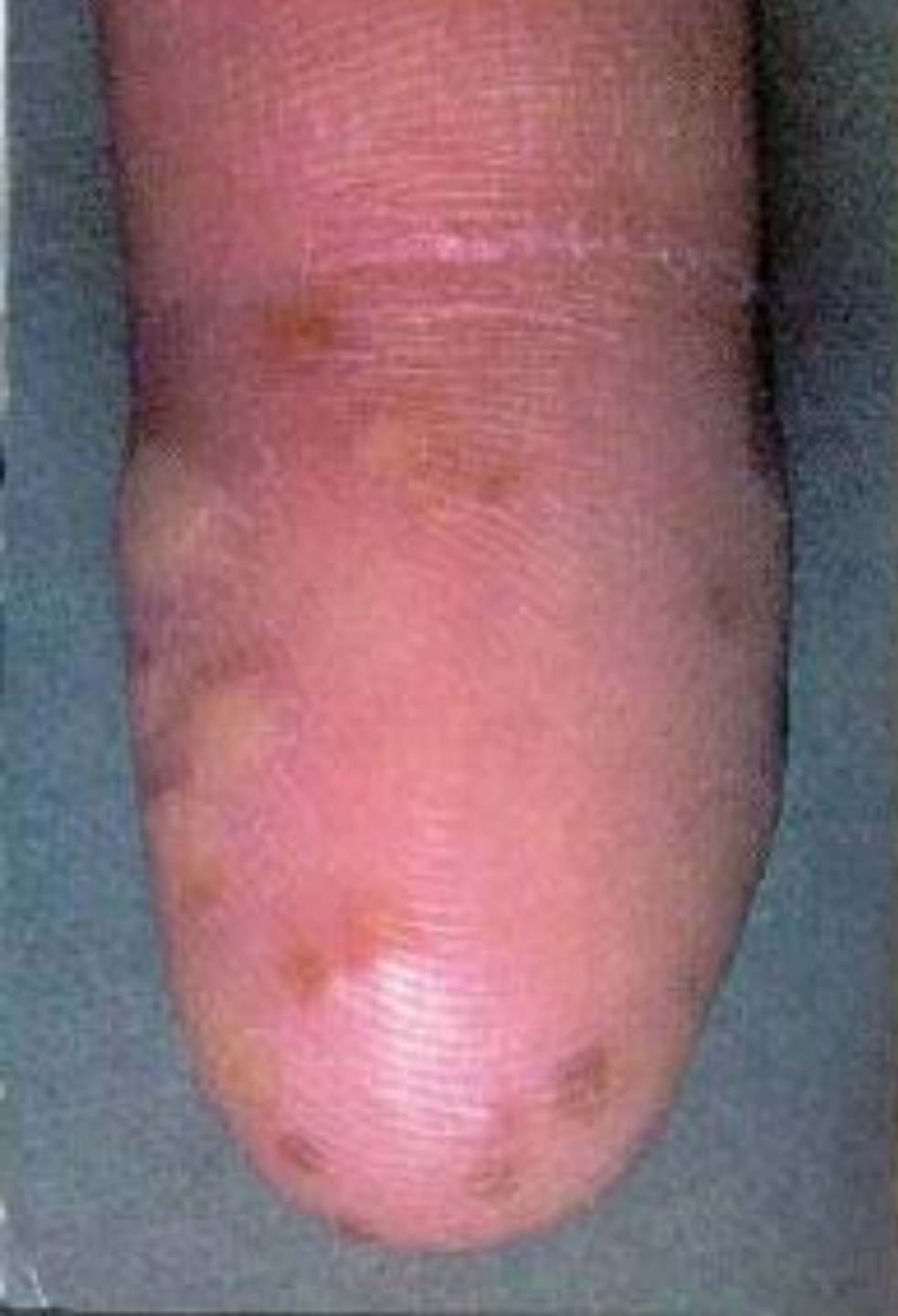

This nurse complains of painful lesions of her index finger.

What are these lesions?

1. Hand/Foot and Mouth Disease
2. Janeaway lesions
3. Calcinosis from CREST syndrome
4. Tophi
5. Herpetic whitlows





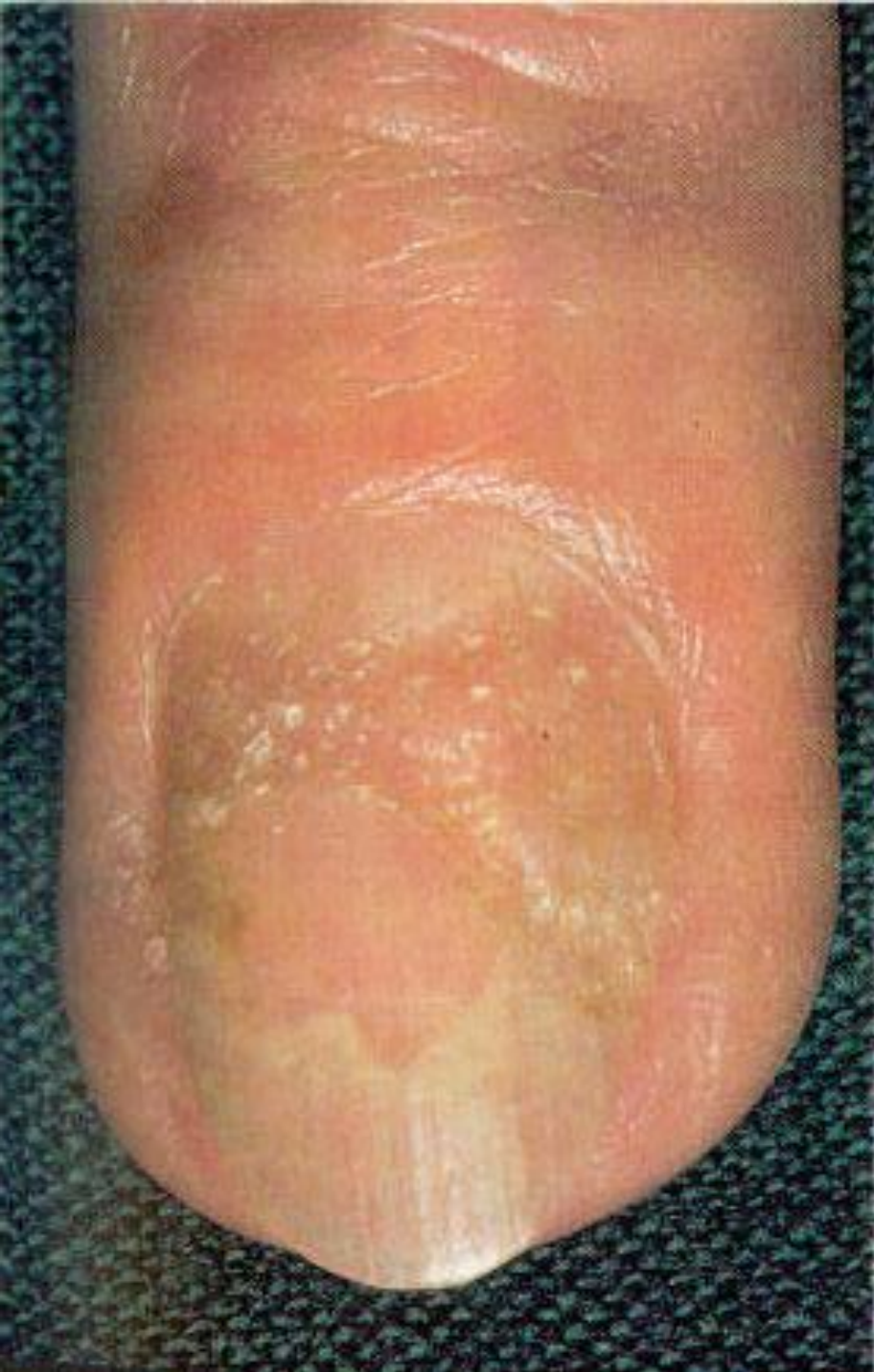

What is the most likely diagnosis associated with the nail abnormalities shown?

1. Scleroderma
2. Trauma
3. SBE
4. Fungal infection
5. Psoriasis





How many hours per week do RMOs in NZ work on average?

- 45
- 55
- 60
- 65
- 70





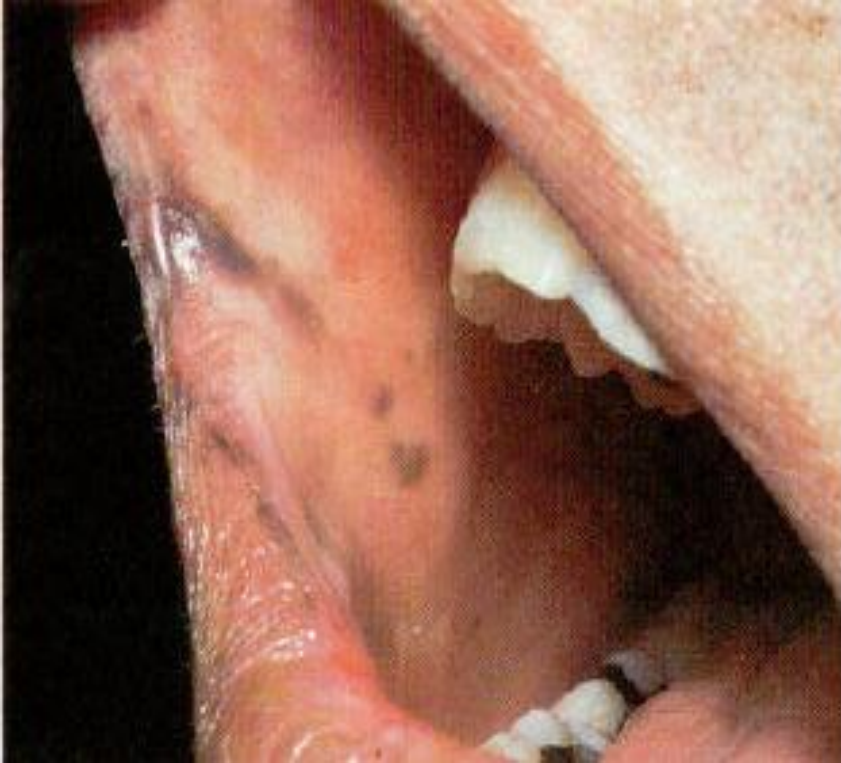

This patient presents with a history of weight loss, tiredness and blackouts
State the likely diagnosis.

1. Adrenal insufficiency
2. Peutz-Jehger's syndrome
3. Amyloidosis
4. Tobacco toxicity
5. TB





The song "Lucy In The Sky With Diamonds" is by what famous band?

- The Monkees
- The Beatles
- The Birds
- The Who





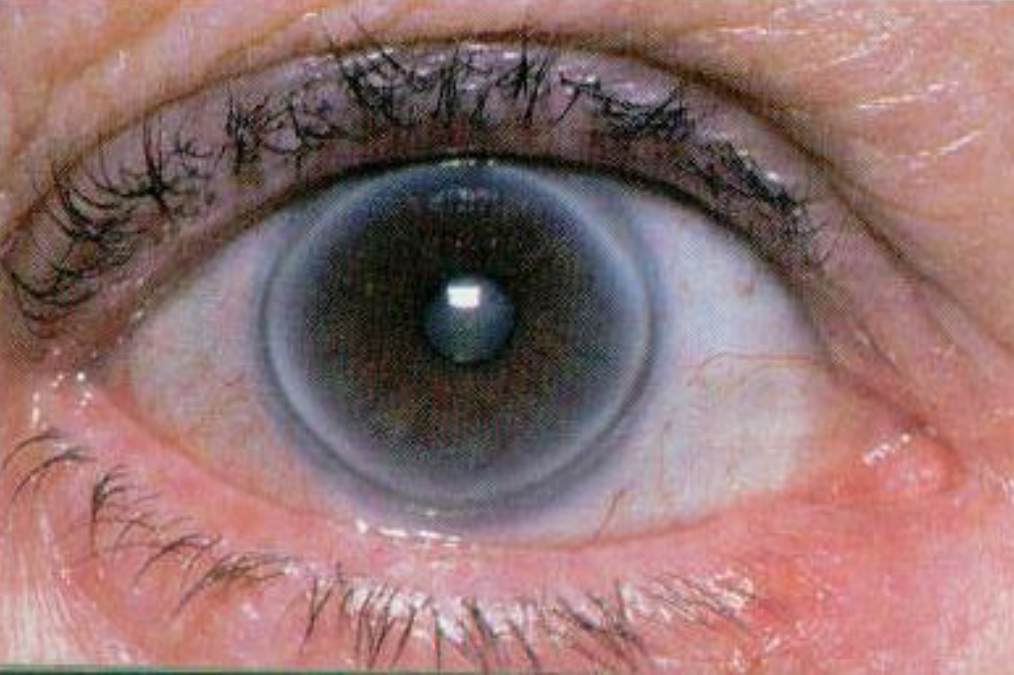

This thirty-eight year old woman has angina pectoris. What abnormality is shown ?

1. Horner's syndrome
2. Corneal arcus
3. Wilson's disease
4. Argyle Robertson pupil
5. Iritis





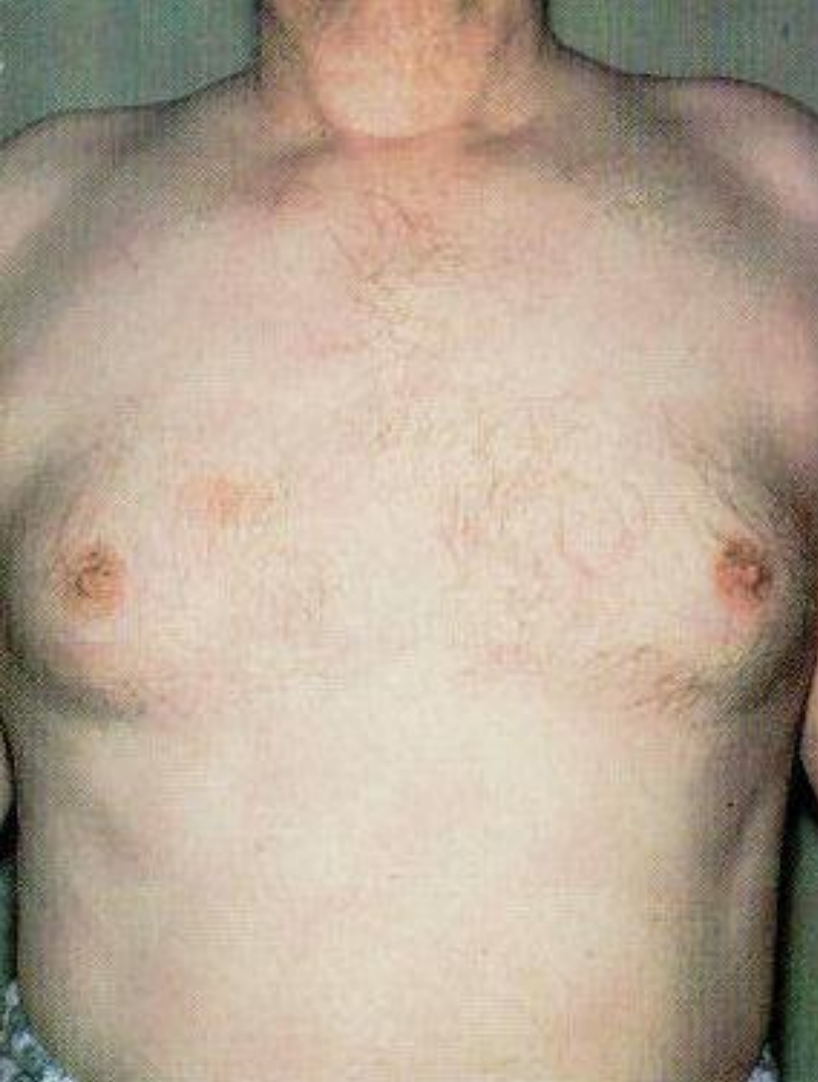

Which drug cannot give rise to this appearance in a male patient ?

1. Spironolactone
2. Digoxin
3. Flutamide
4. Cimetidine
5. Penicillin



Which of these islands does not belong to Italy?

- Sicily
- Capri
- Sardinia
- Paxos



Which Shakespearean character died from poison?

- Hamlet
- McBeth
- Juliet
- Julius Caesar

