

Painful lesion on right side of chest for 2 days



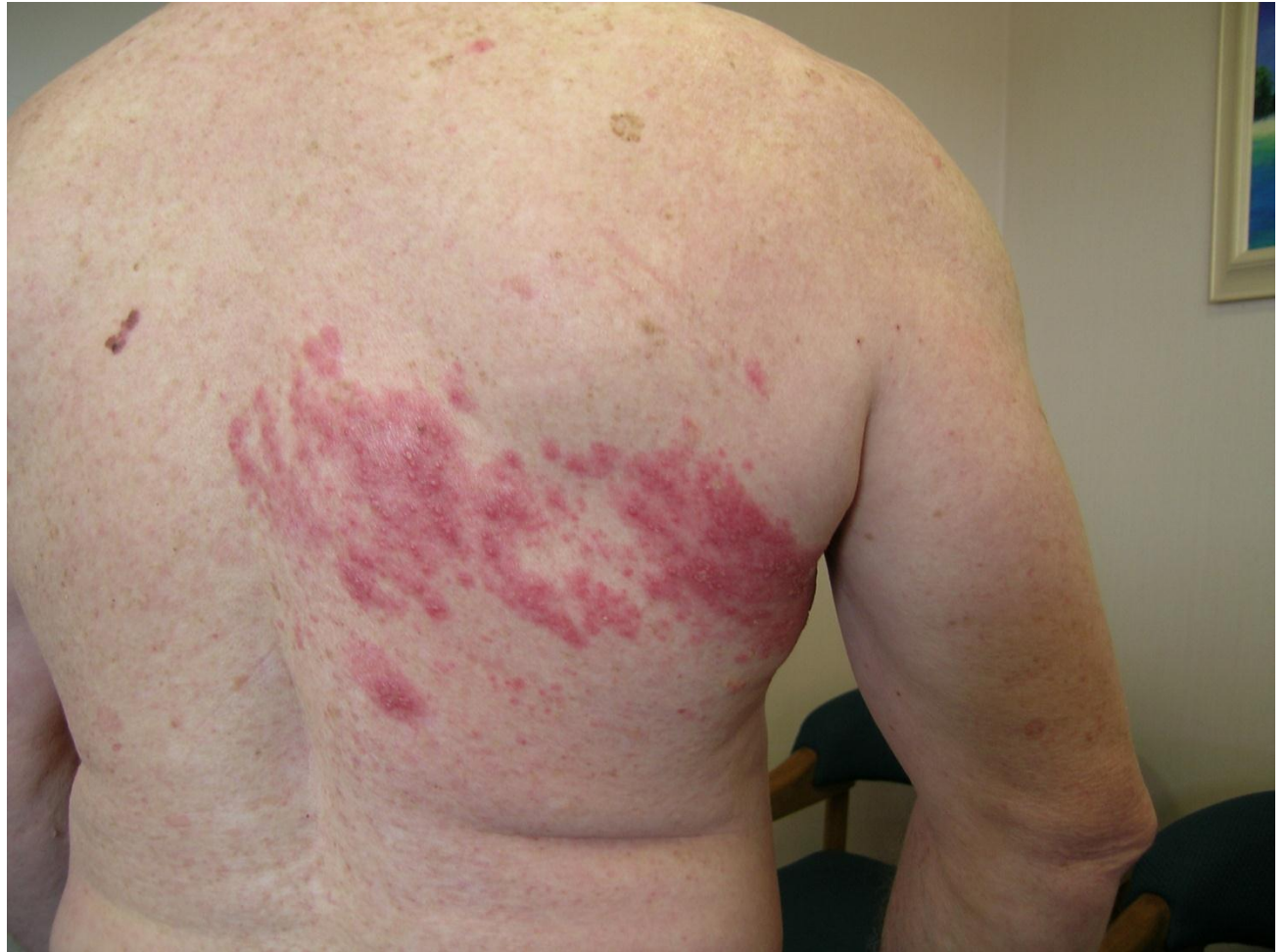

Pt feels unwell and given amoxil for urti 3 days ago; mildly itchy



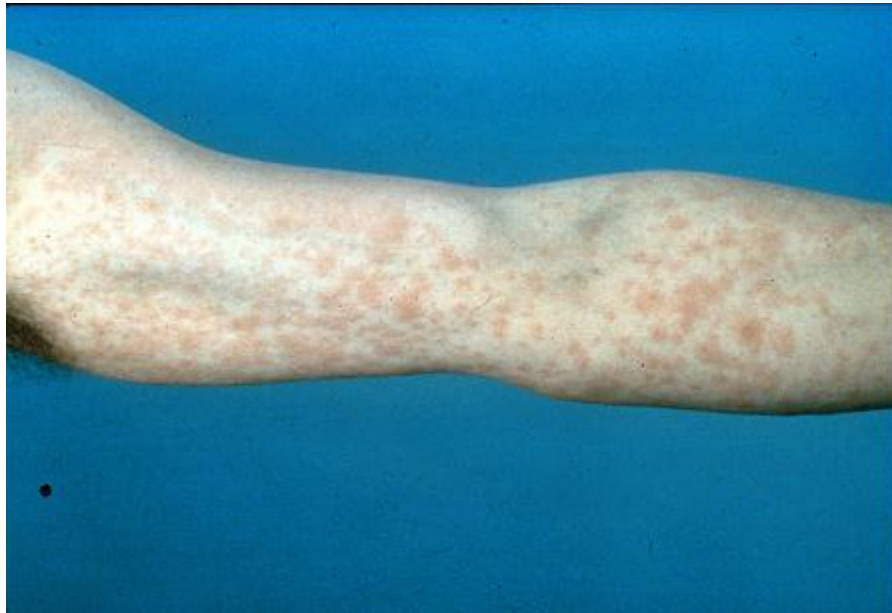

Pustules on face and neck



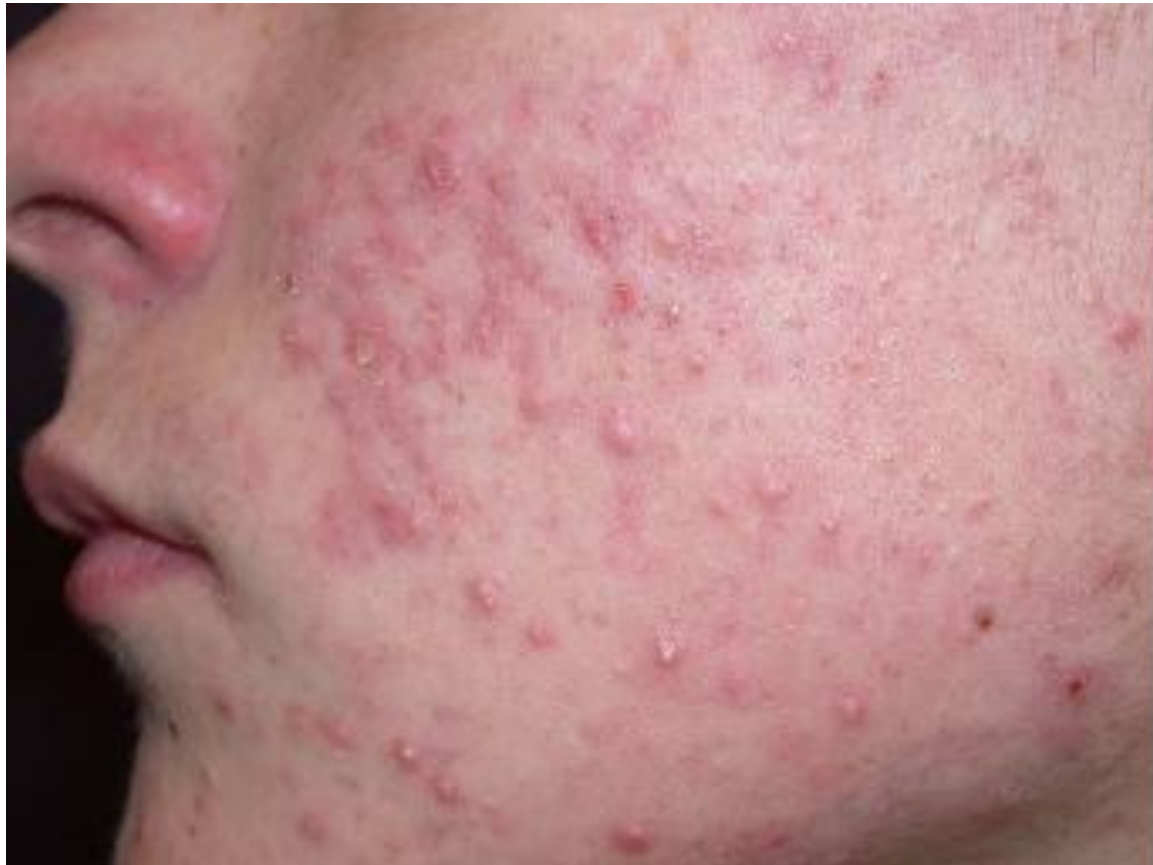

Macerated area between 4th and 5th toe



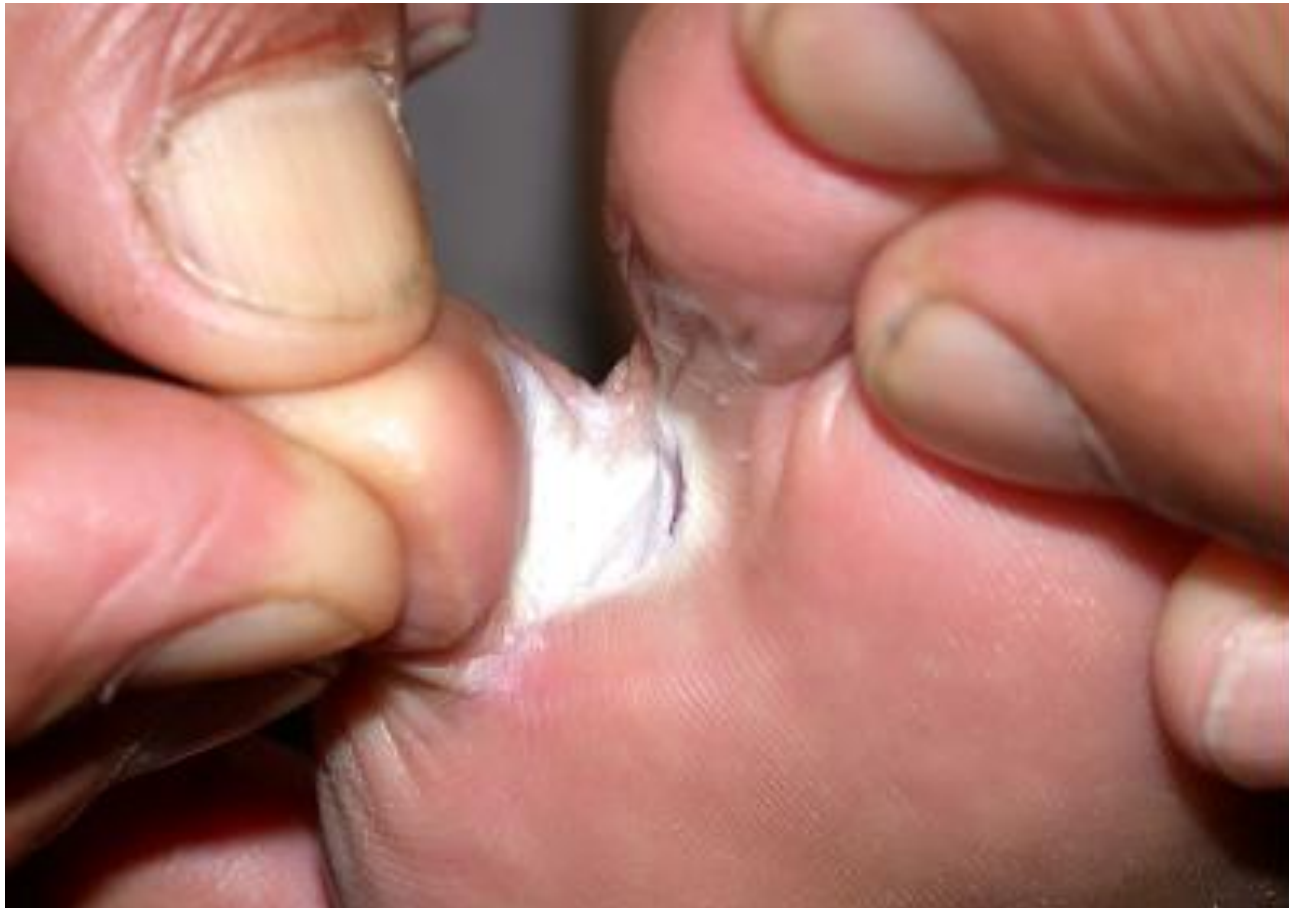

Very itchy leg in 2 year old child; present for 3 months and on face as well



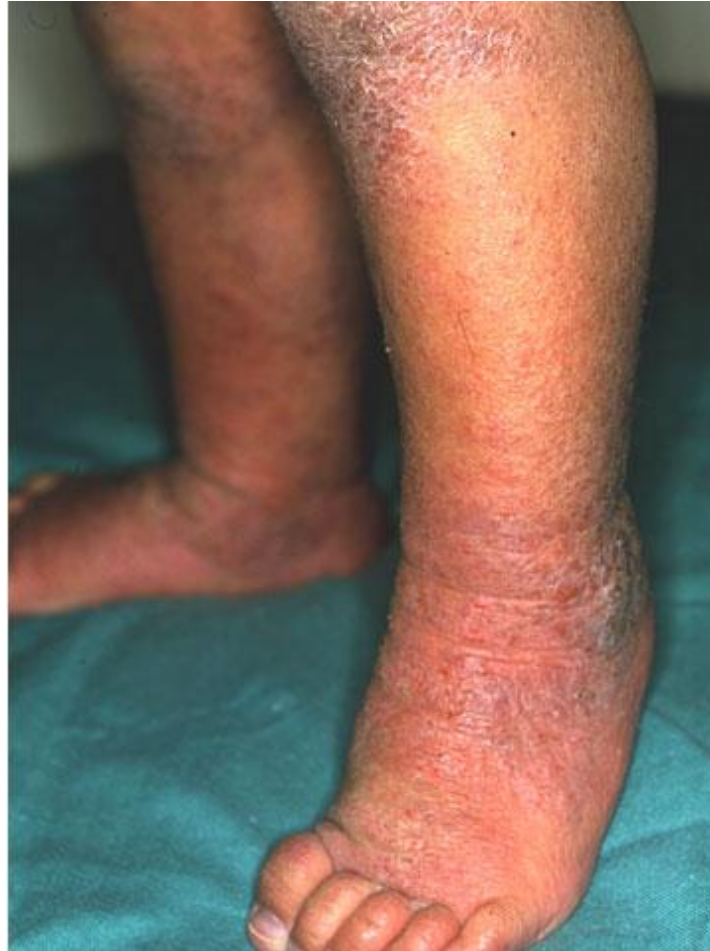

Red scaly lesion on back of hand, not itchy or painful. Present for over one year and patient aged 70 years



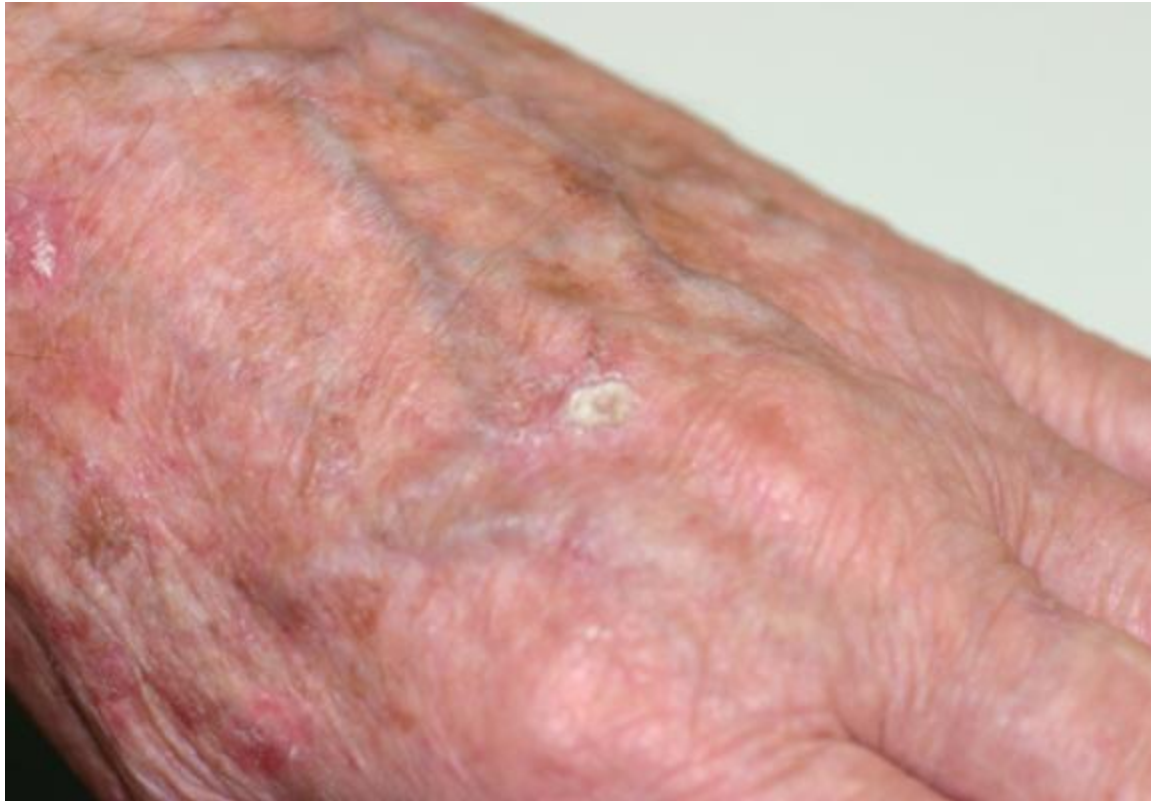

18 month old child,febrile, and looks very sick. Lesions are non blanching



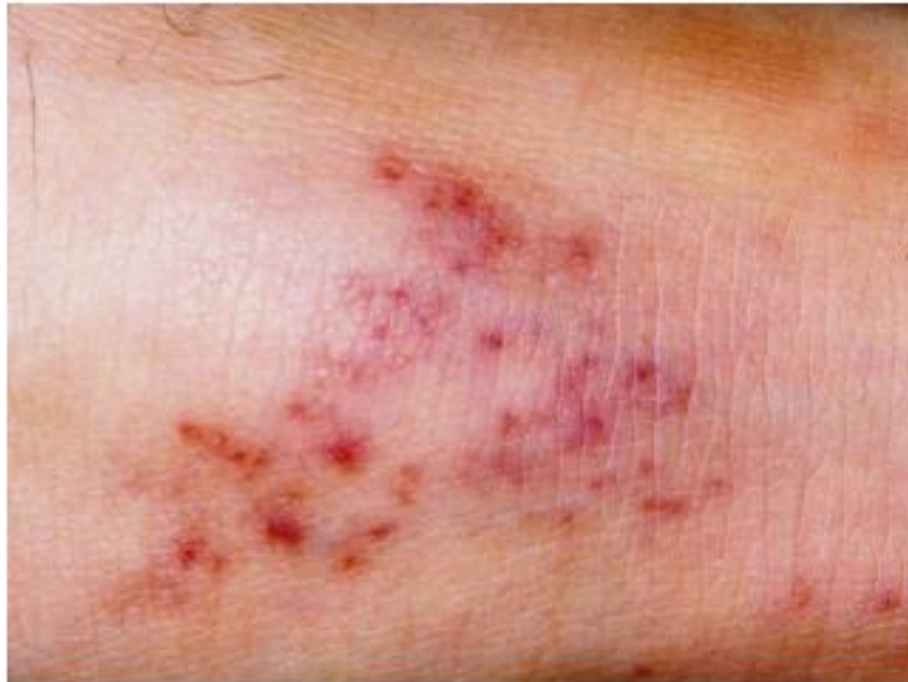

Very itchy lesion on antecubital fossa



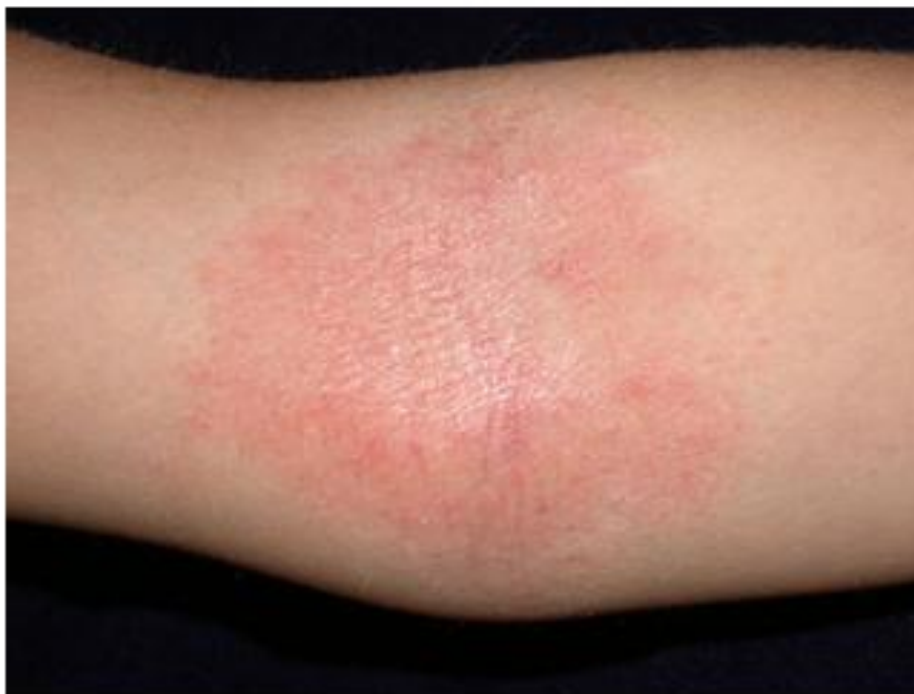

Moderately itchy lesion left axilla, recurrent



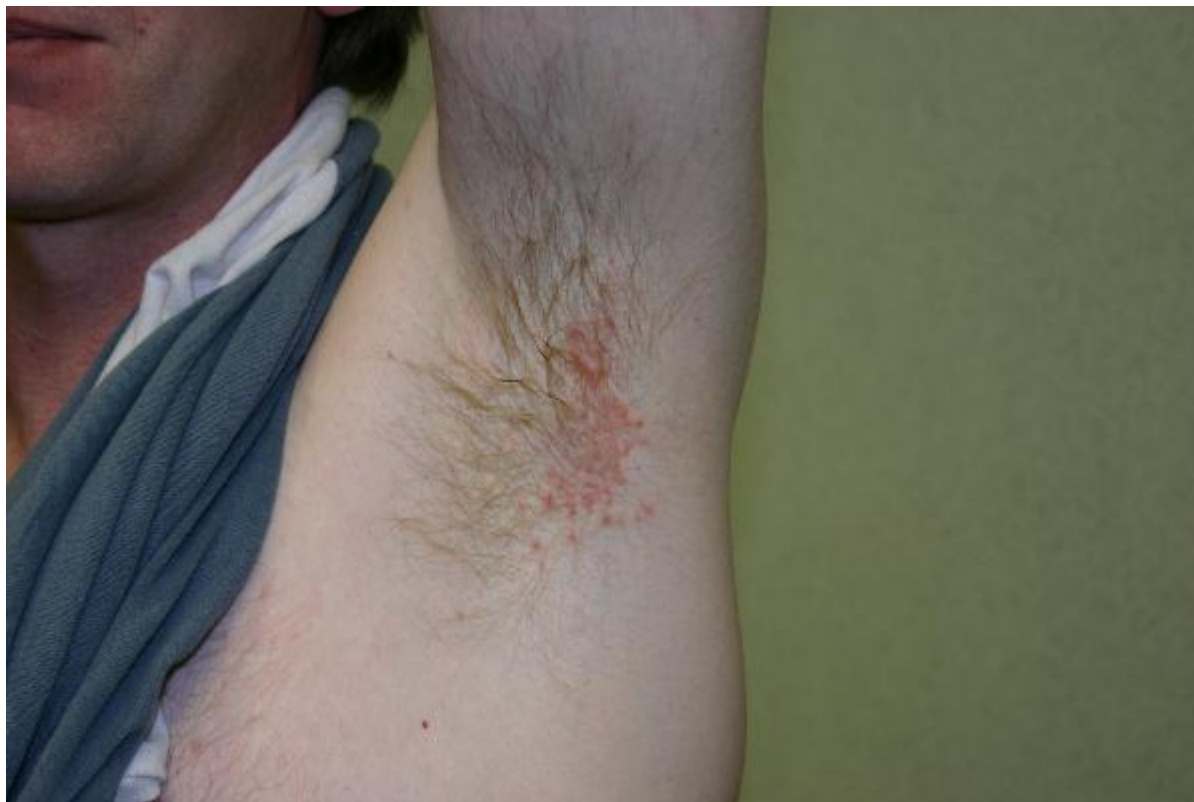

Very painful red lump on forehead; duration 4 days



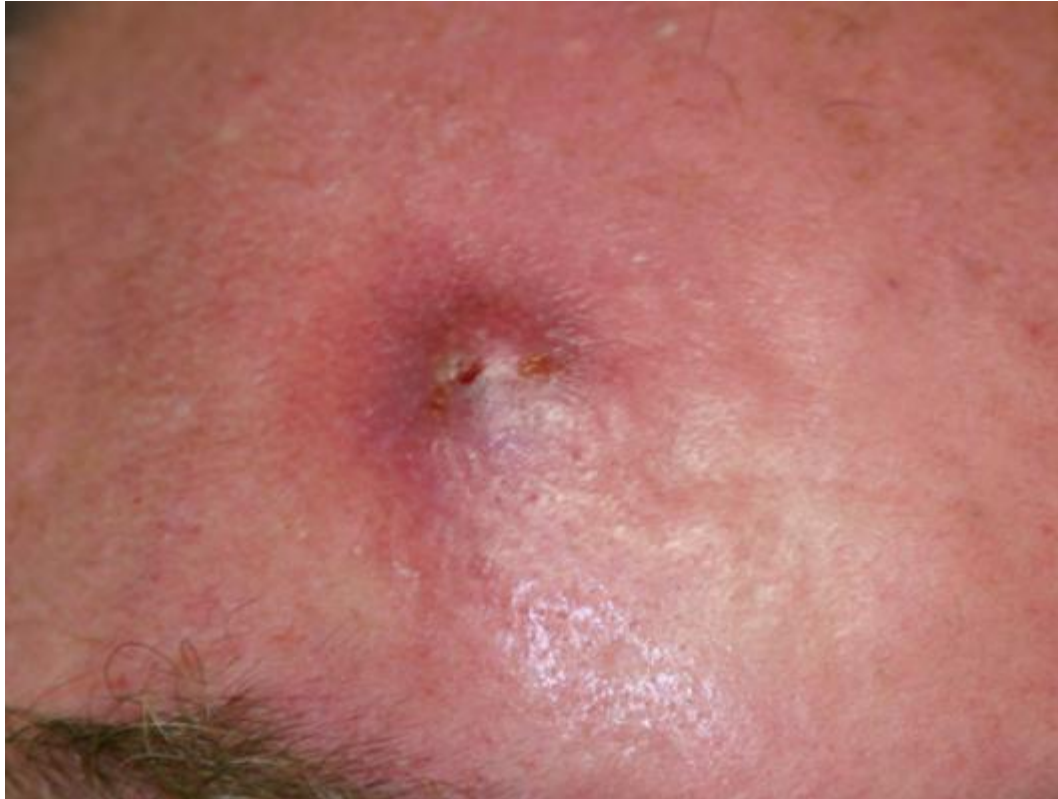

Painful expanding lesion on right lower leg



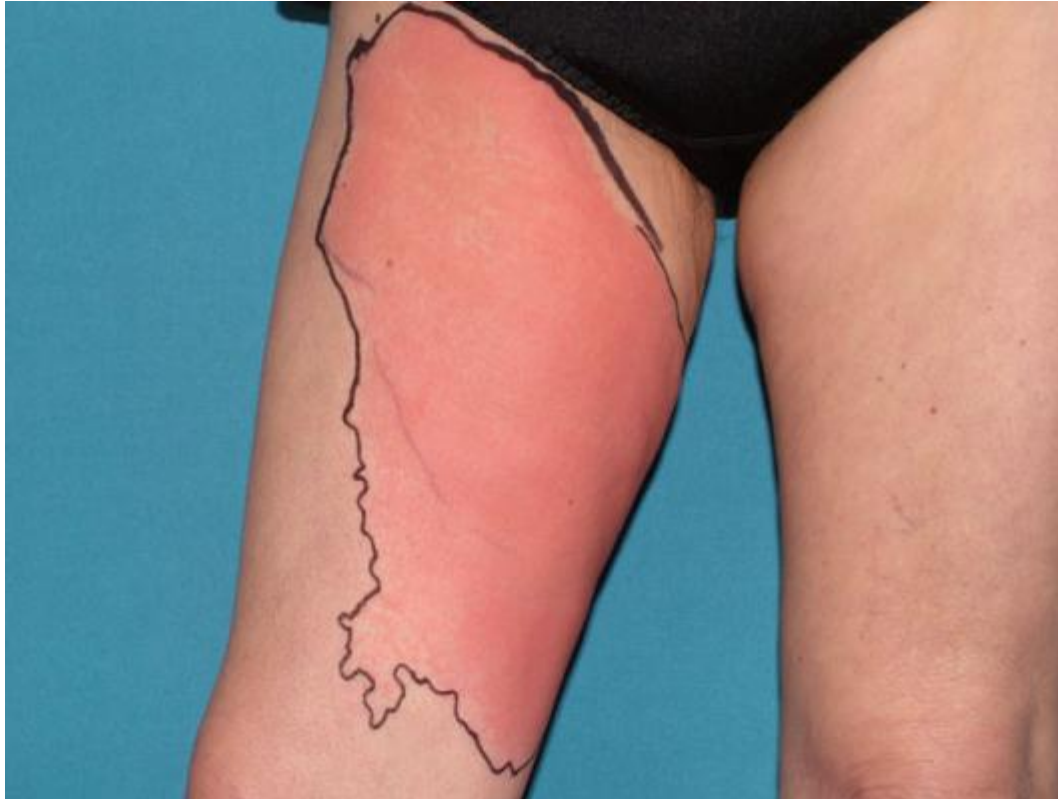

Very itchy lesion left ear lobe



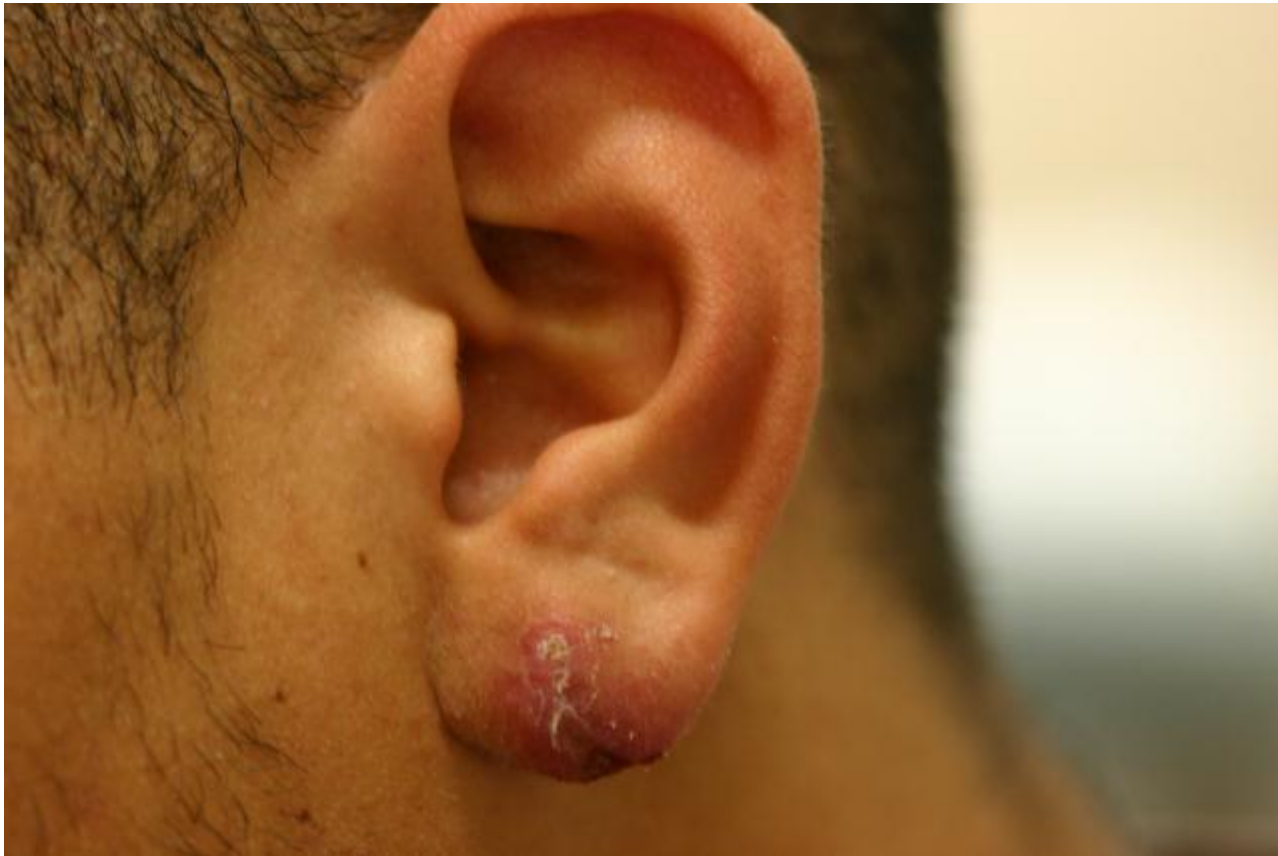

Very itchy lesion left wrist



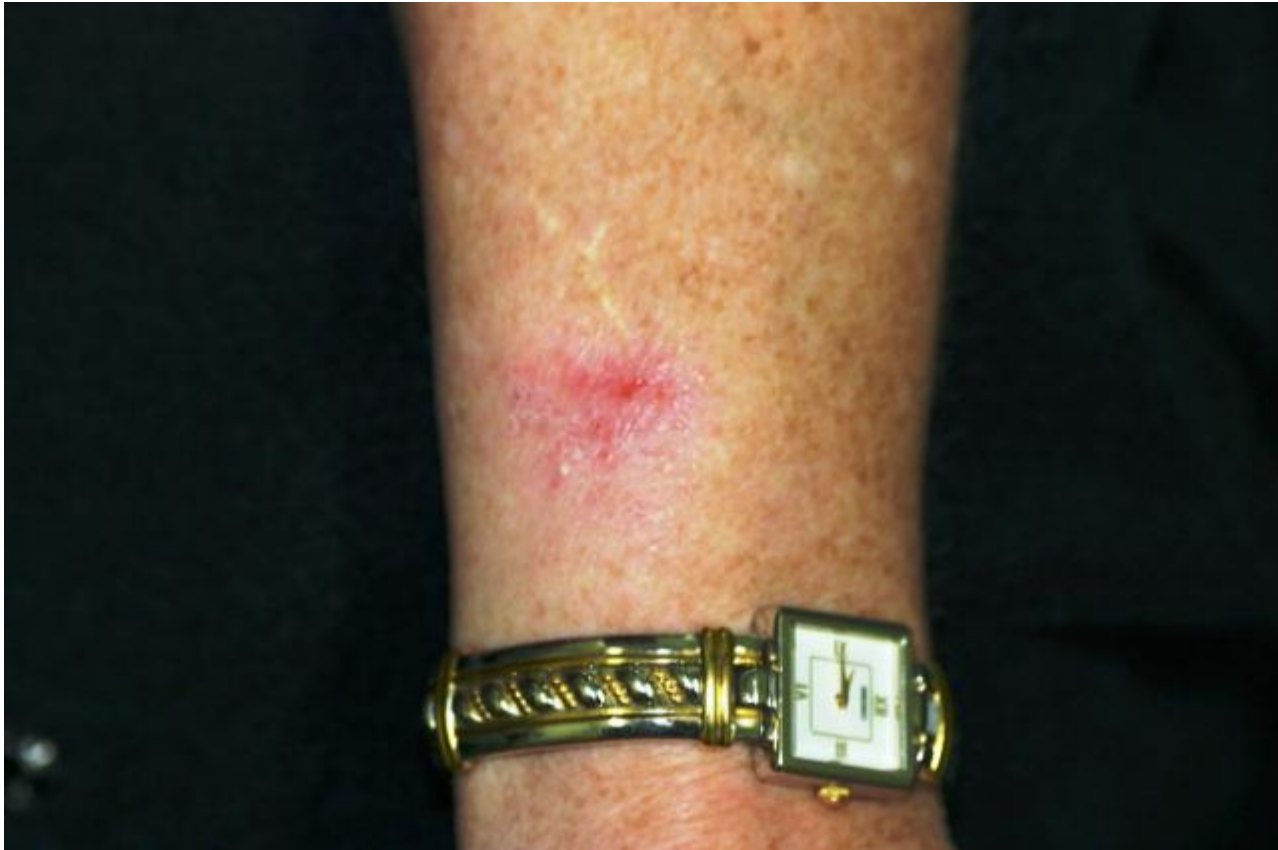

Itchy lesion on face and neck; moist



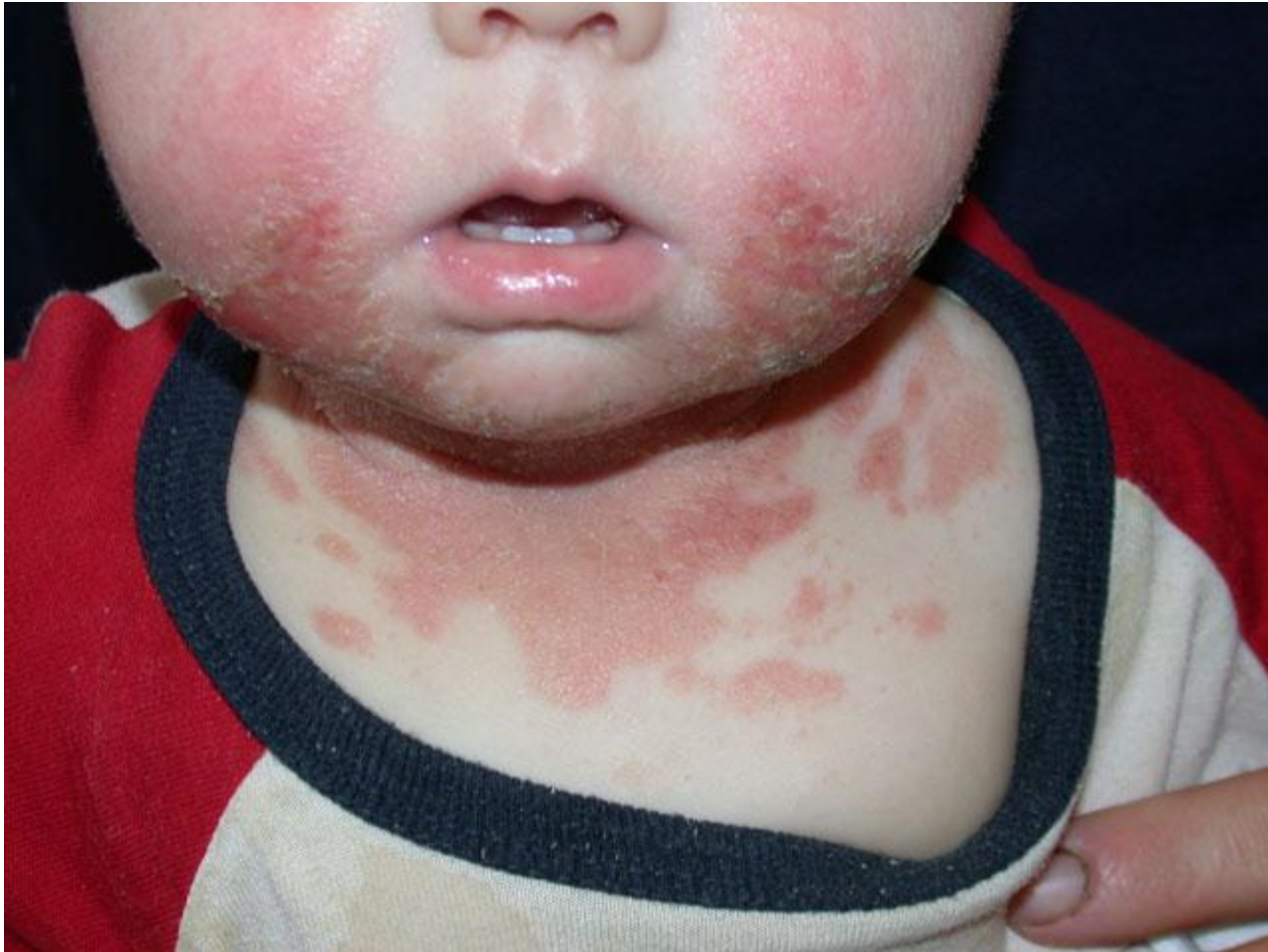

Non recurrent crust lesions on trunk



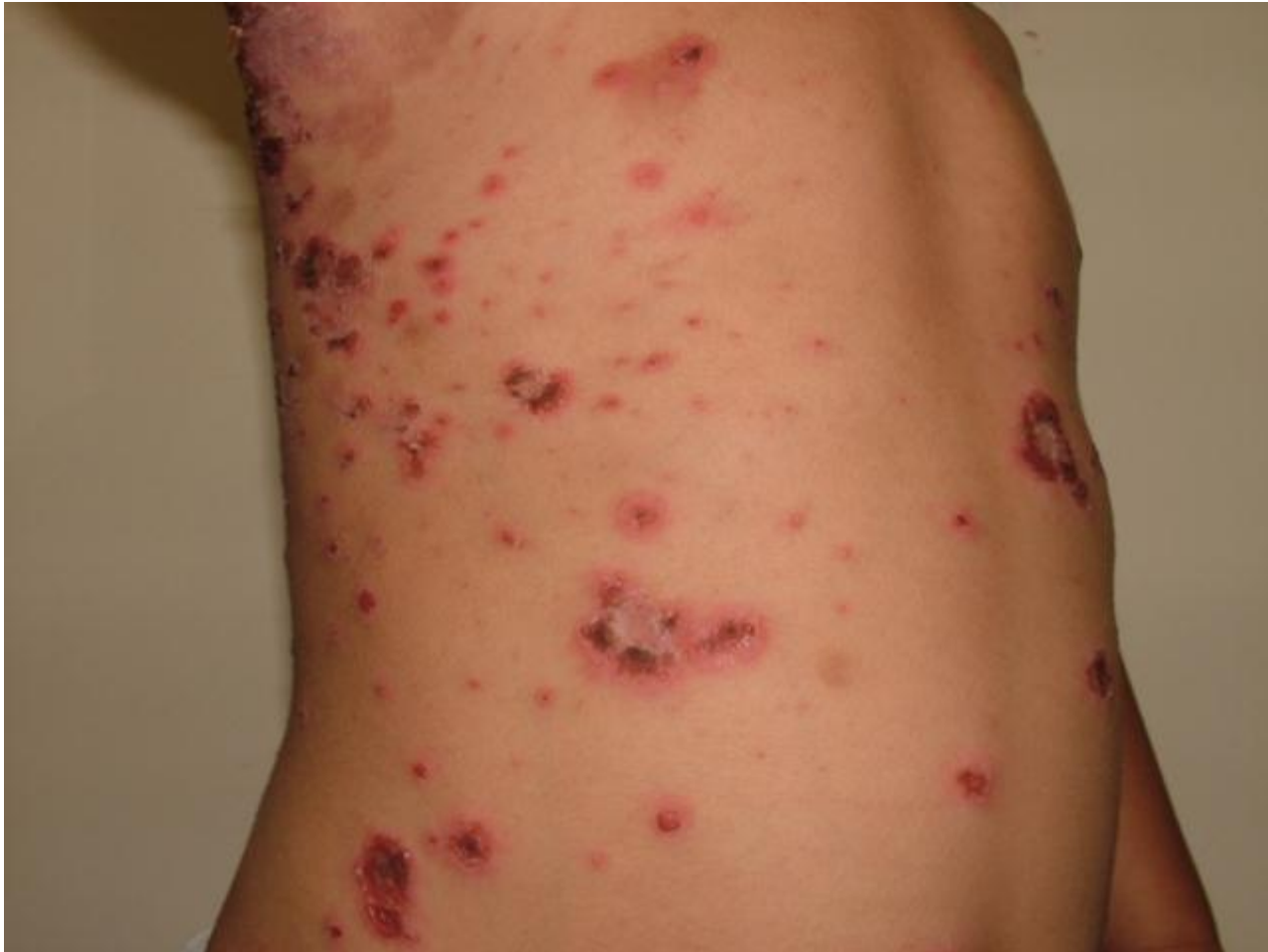

Scaly lesions on cheeks and nasolabial folds



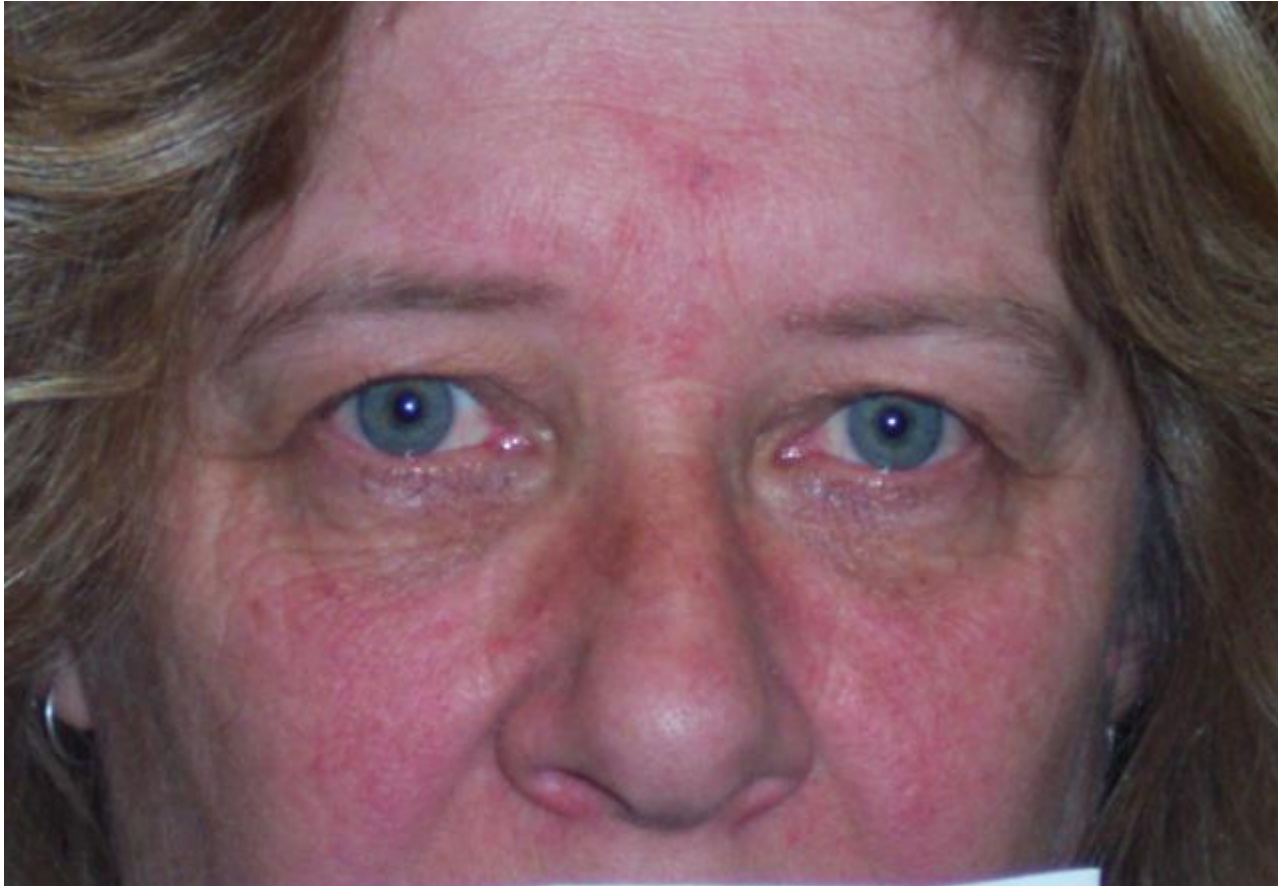

Very itchy lesion on back of 53 year male. Present for 3 months and he also has itchy lesions on leg and trunk



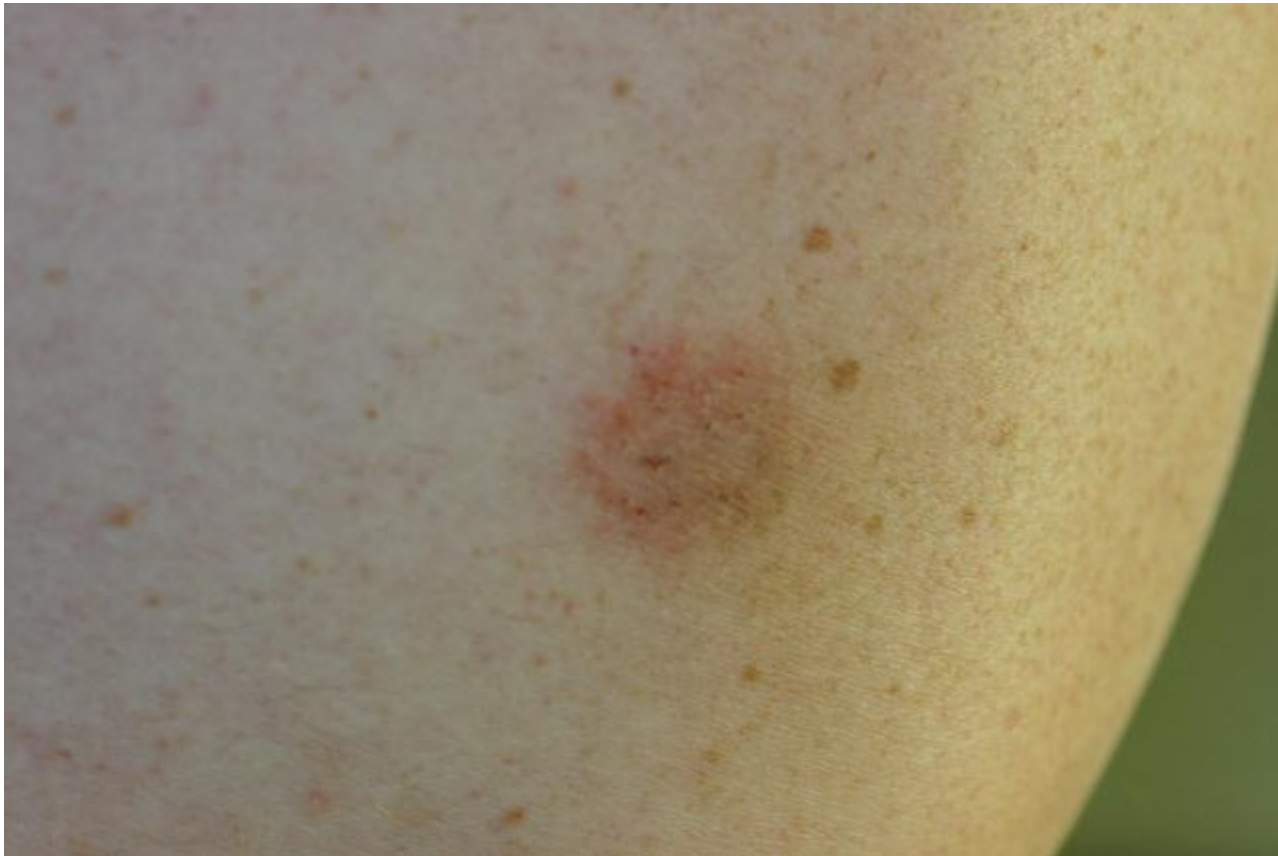

Itchy lesion behind left ear with some green pus



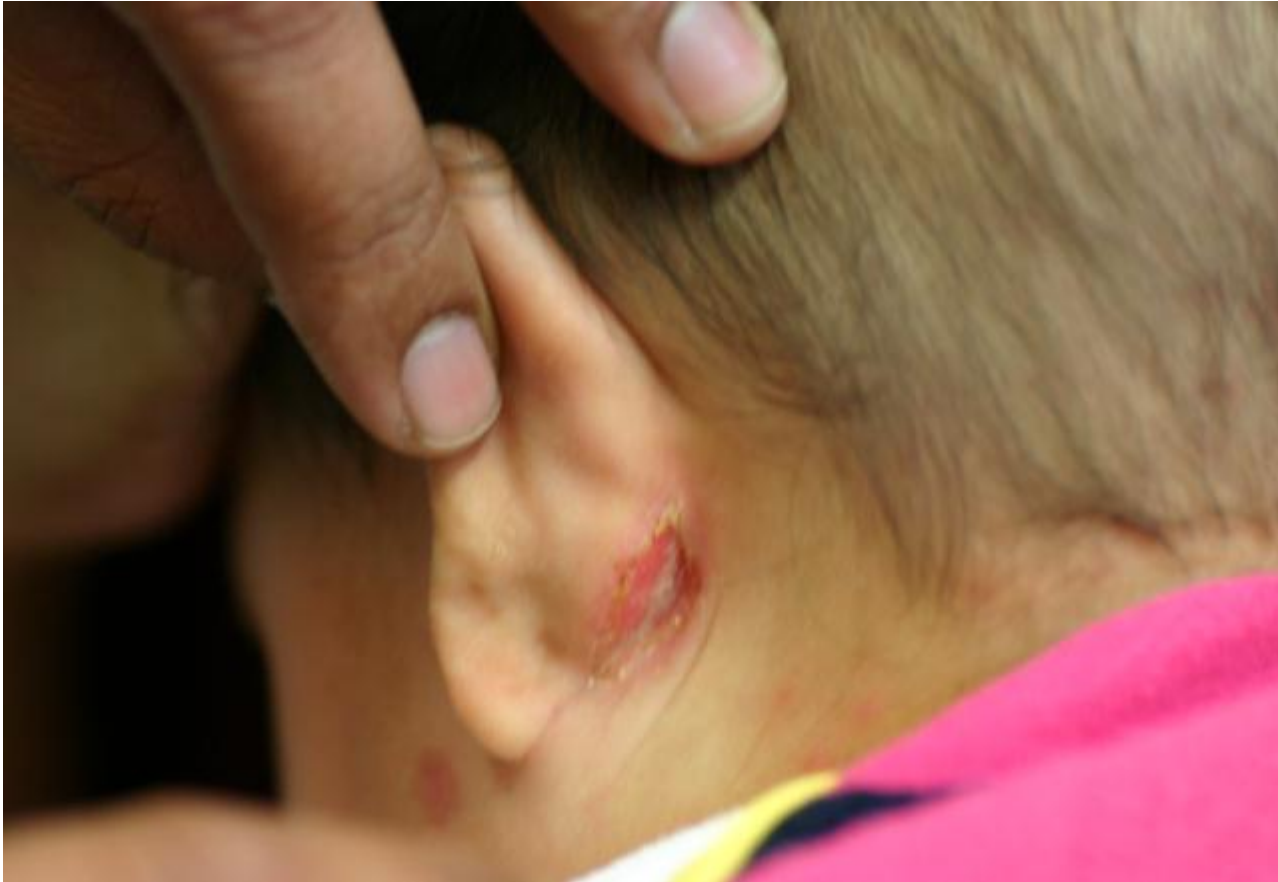

Previous slide 3 days after treatment with hydrocortisone cream 1%



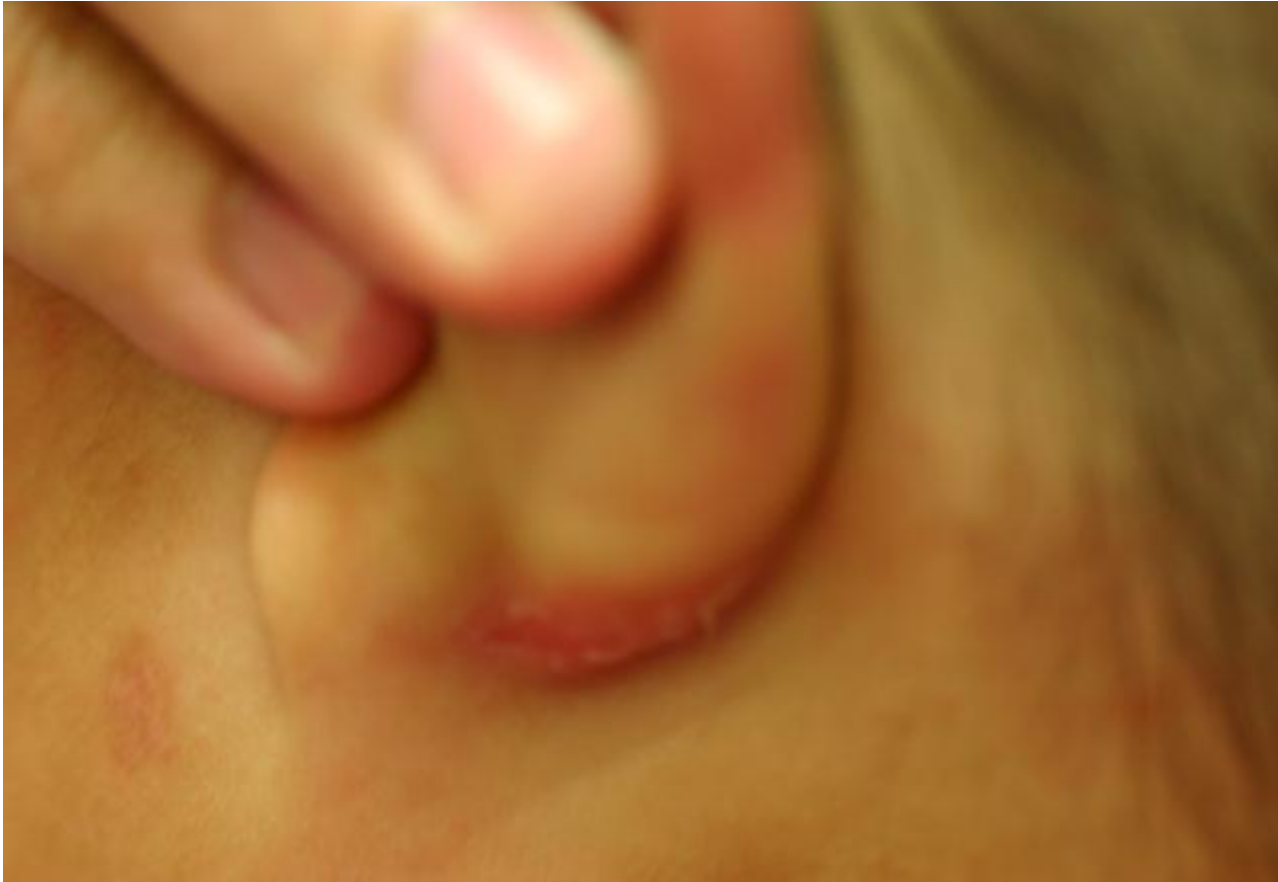

Mildly itchy scaly slowly expanding lesion present for 2 months on antecubital fossa.



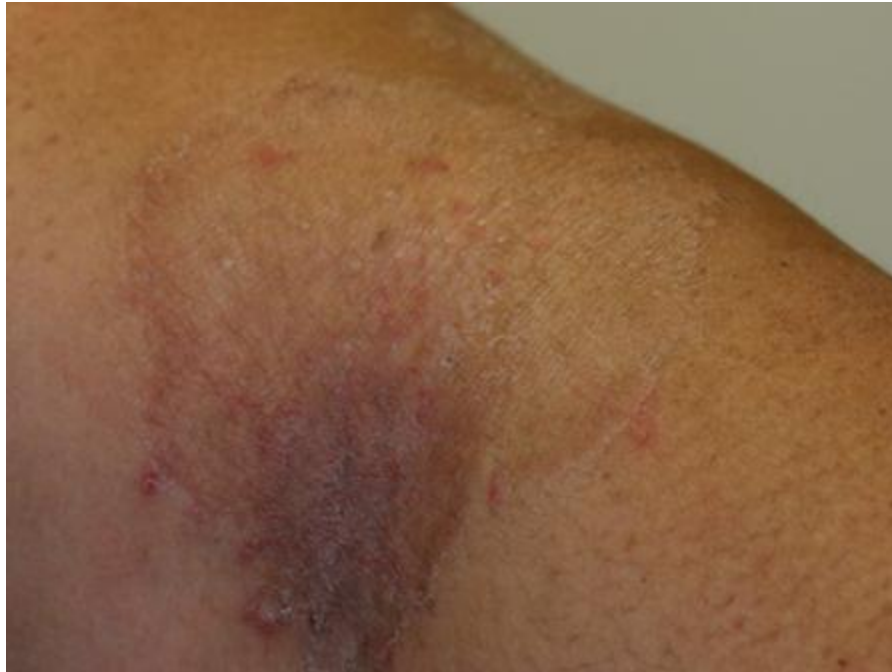

Very itchy lesions lower legs in 63 year old man



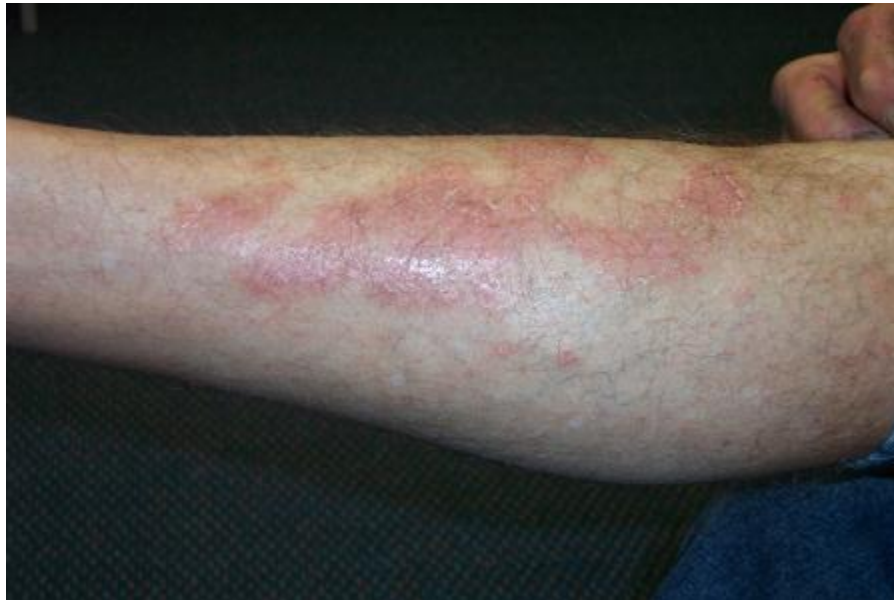

Mildly painful lesion around mouth in 28 year old woman



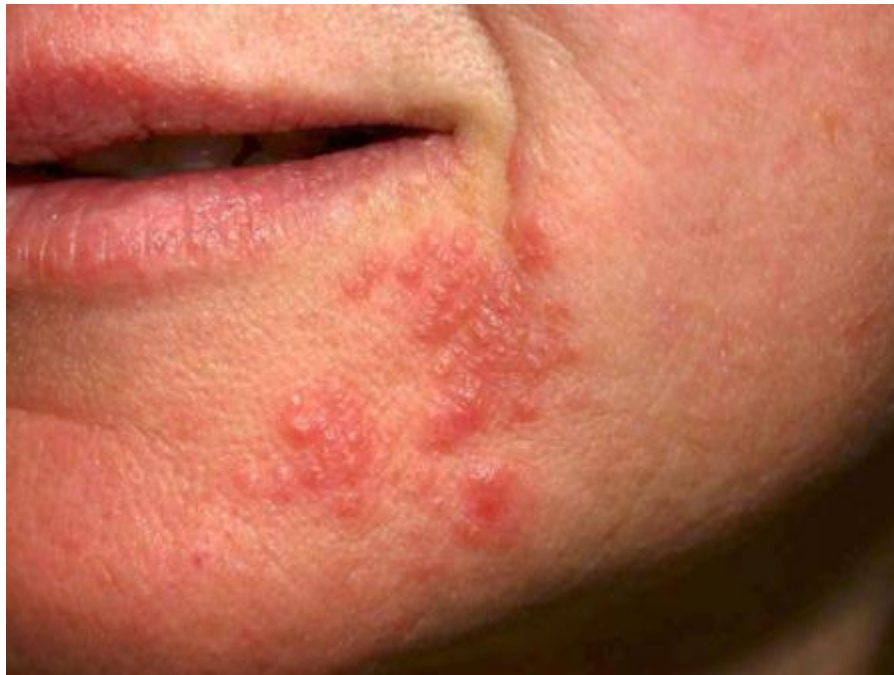

Mildly itchy expanding rash in groin of 24 year old male



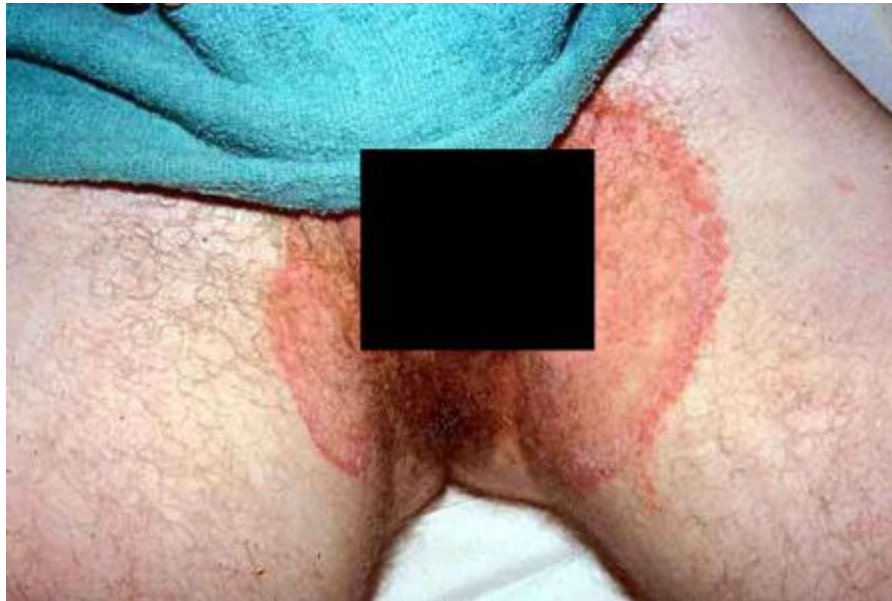

Scaly lesion on nose and in beard of 60 year old man



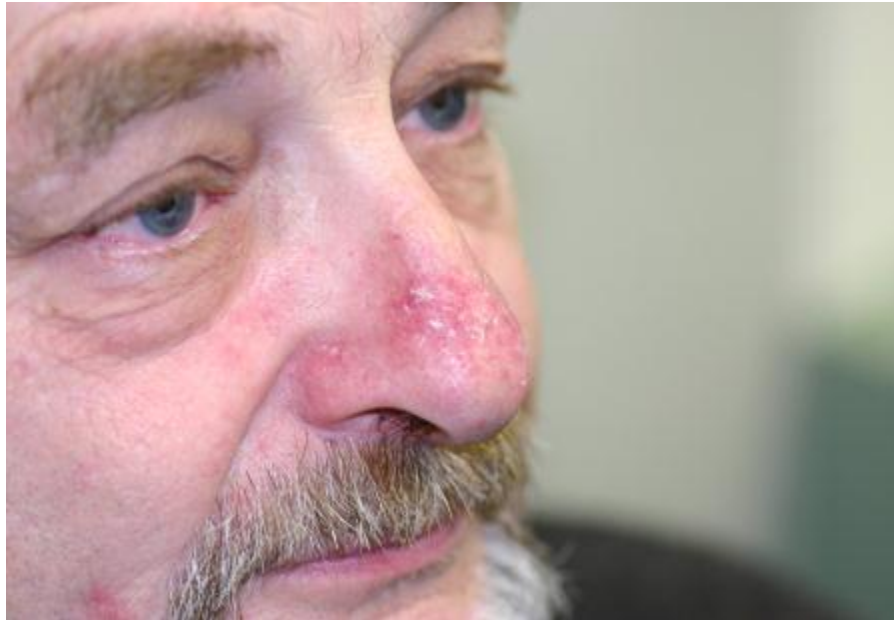

Very itchy hand in 25 year old



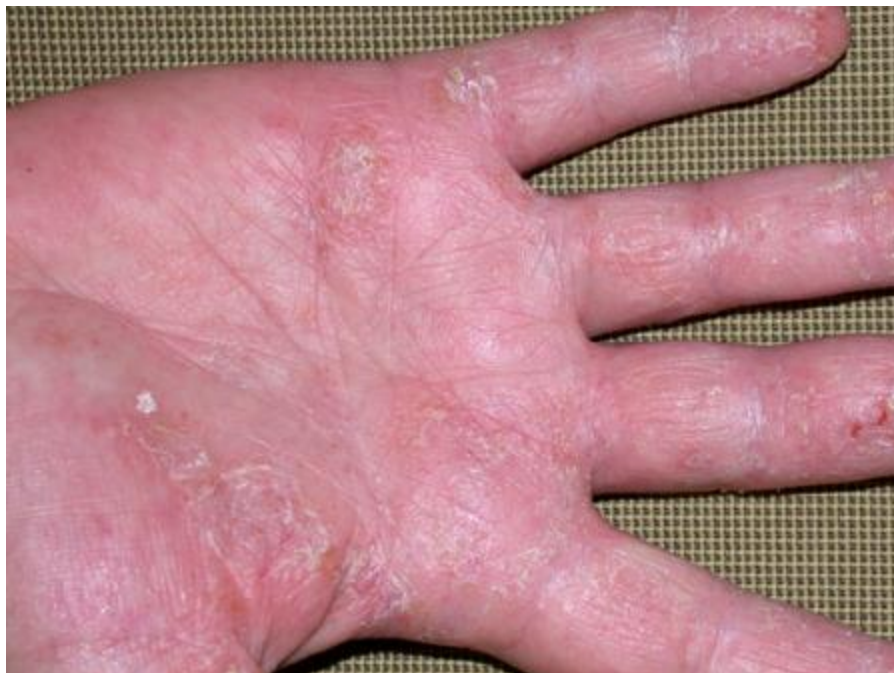

Oval lesions on trunk, mildly itchy & started with a circular patch on shoulder.
Male aged 22 years



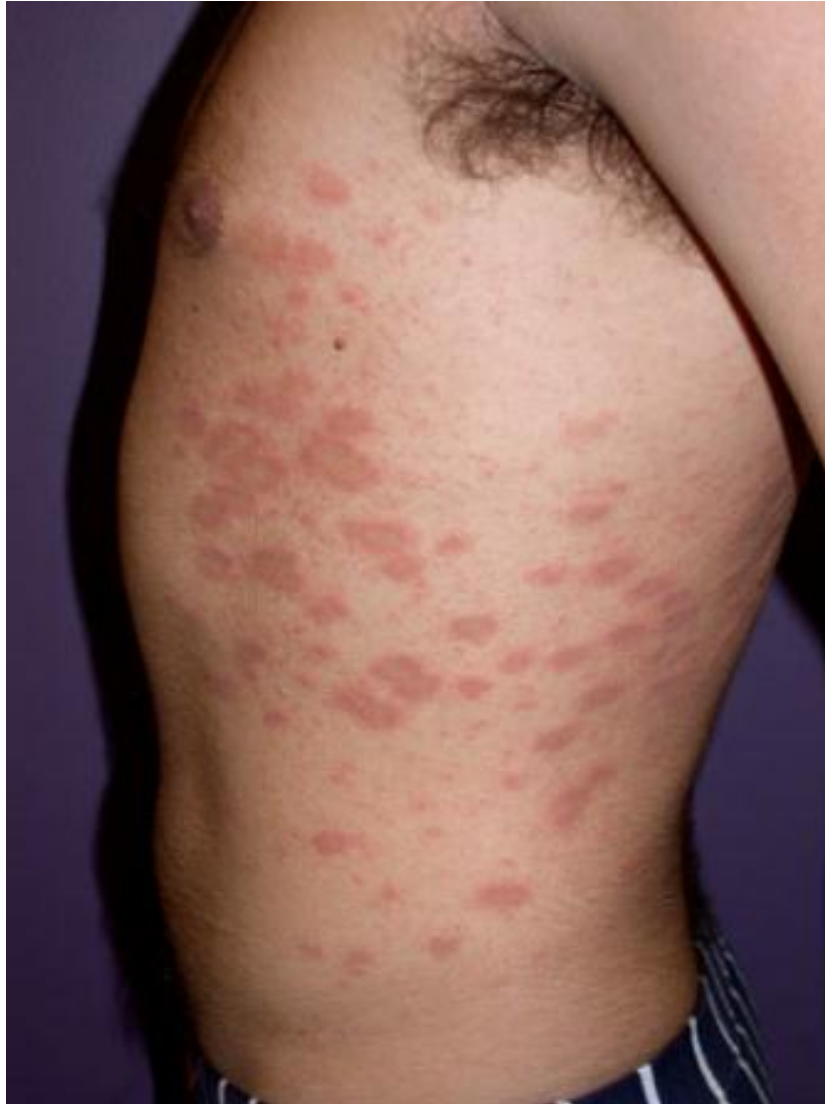

Non itchy scaly red rash on trunk. Note diffuse scale



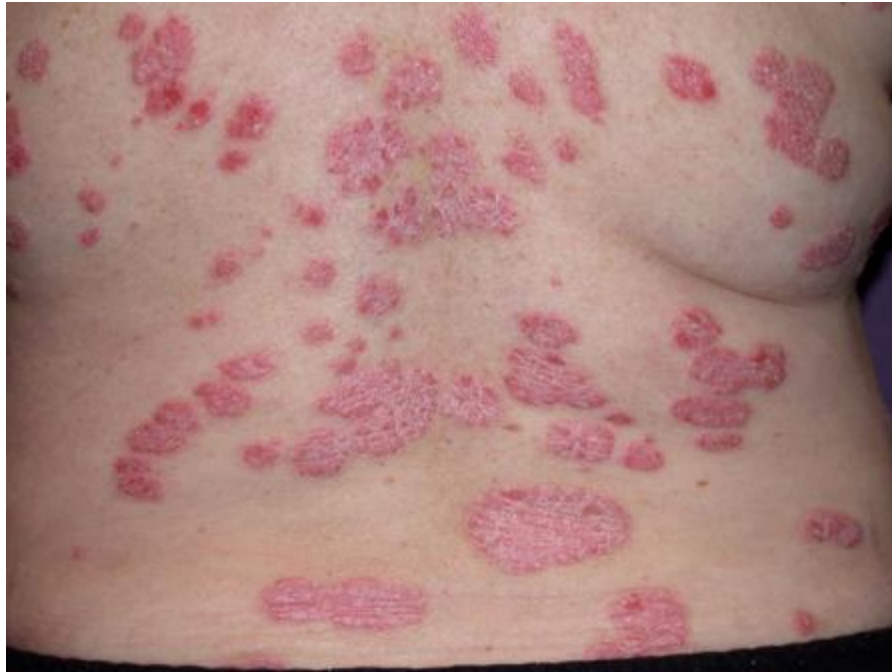

Small non itchy scaly red rash and present for over one year



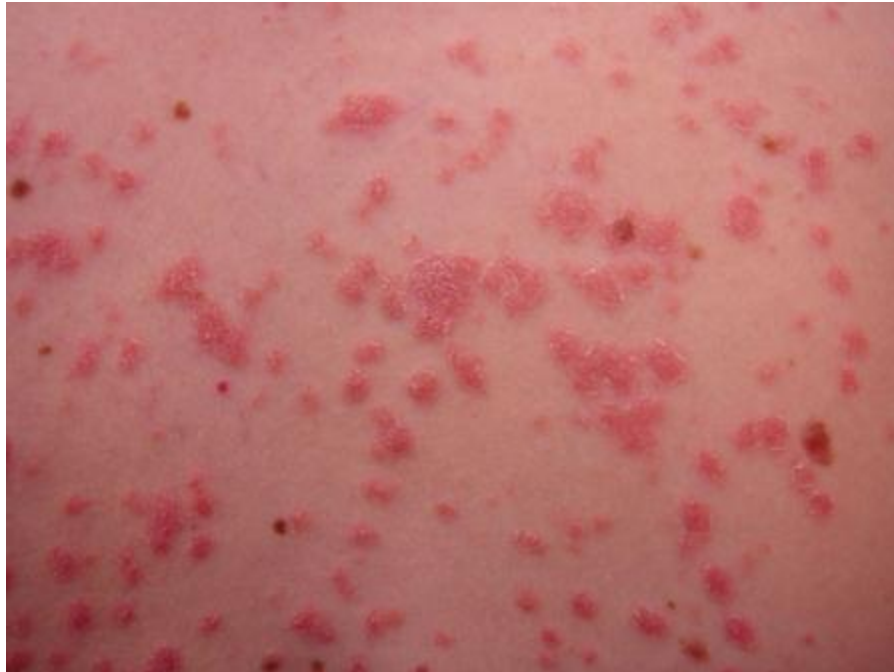

Non itchy lesion present for over one year on upper arm



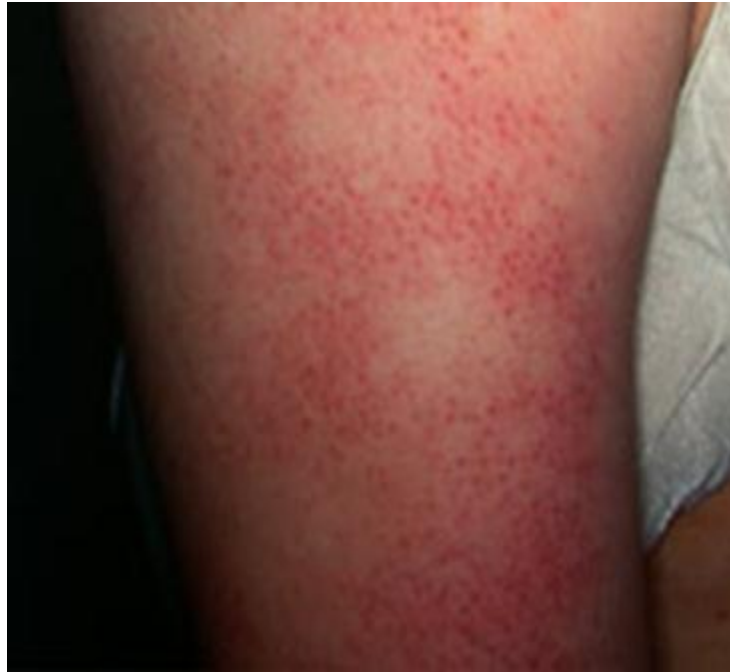

Scaly hair loss in a child



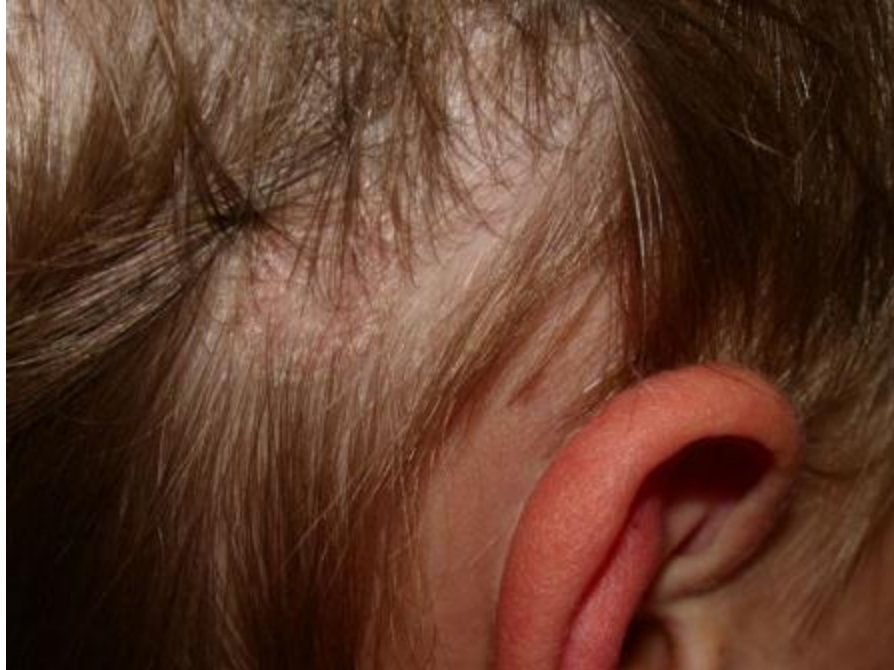

Mildly itchy scaly lesions on trunk; expanding



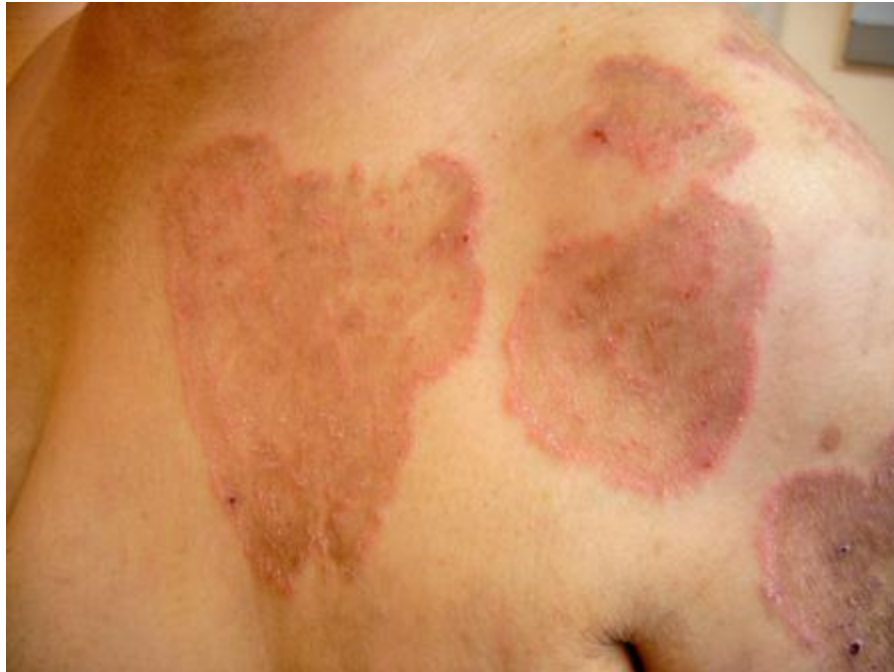

Scaly itchy lesions on foot



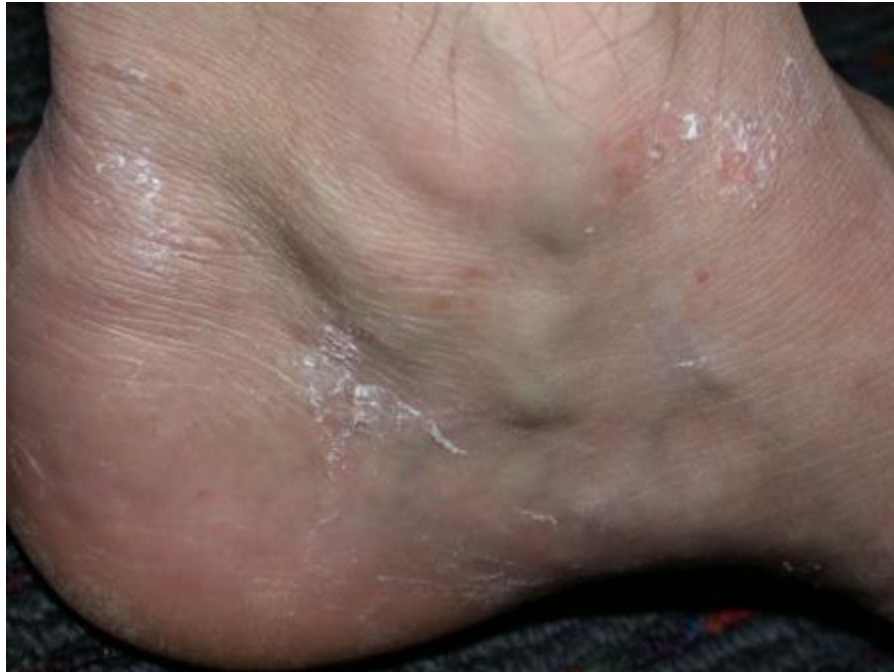

Brown scaly area on big toe



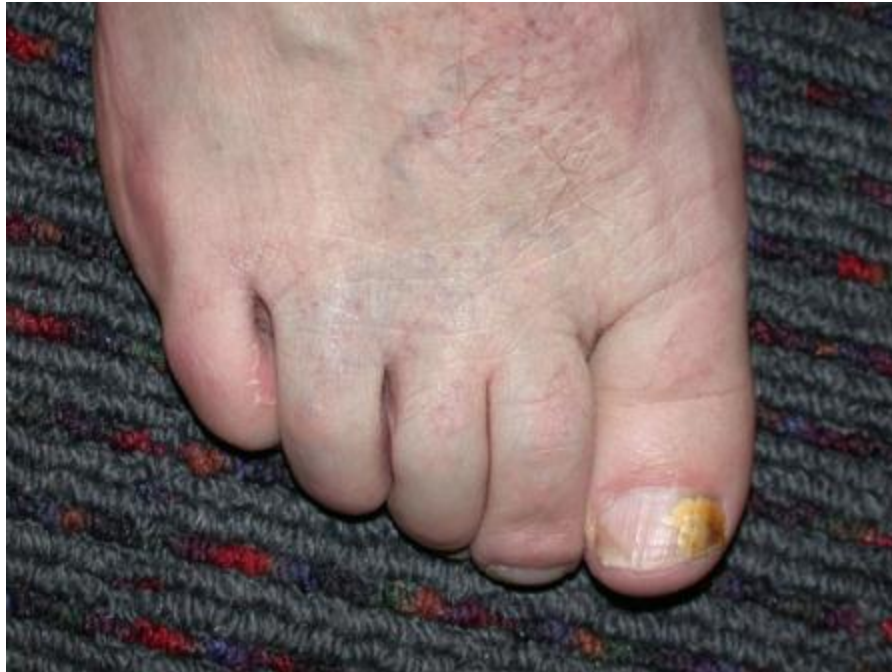

Very itchy red rash over trunk



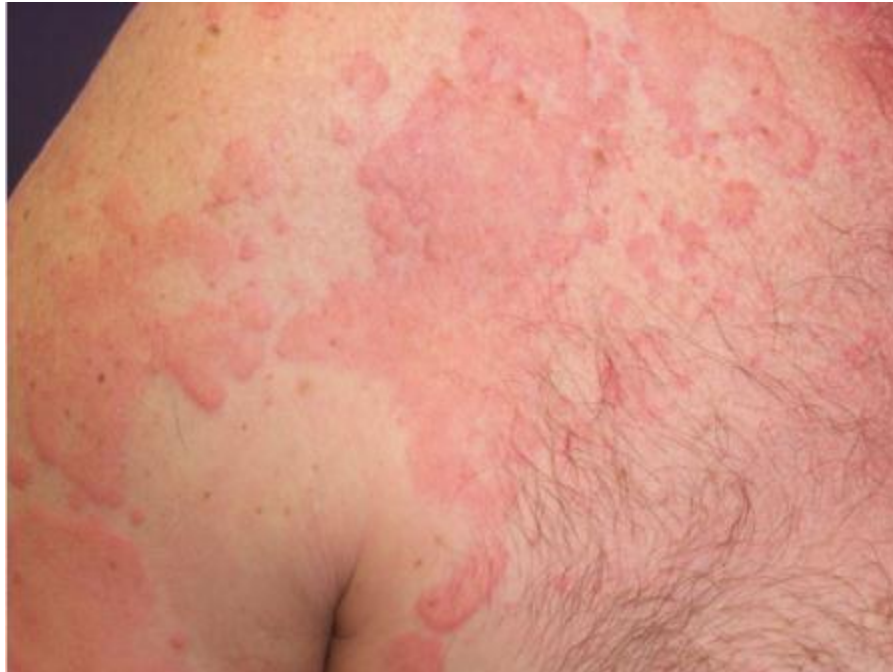

Very itchy lesion just off the elbow



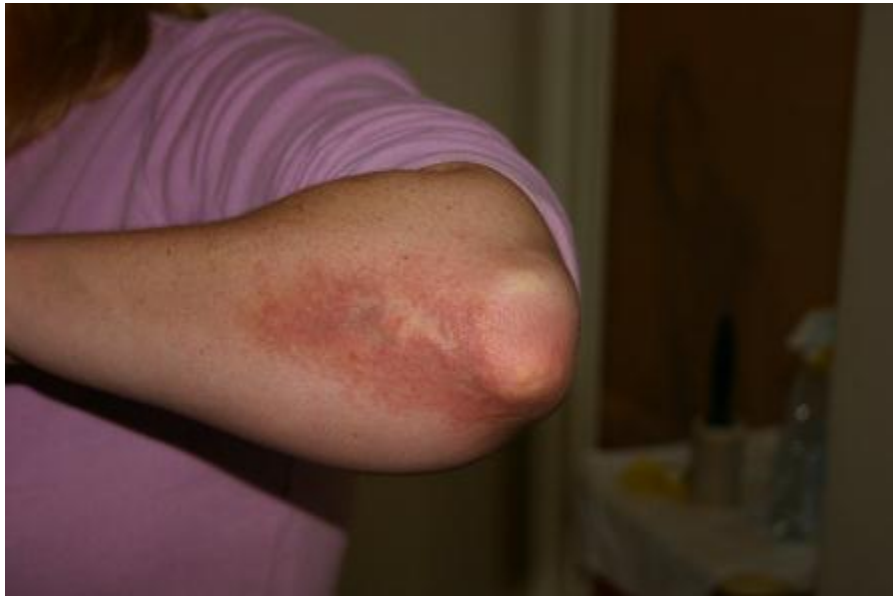

Red rash under breast which is not moist



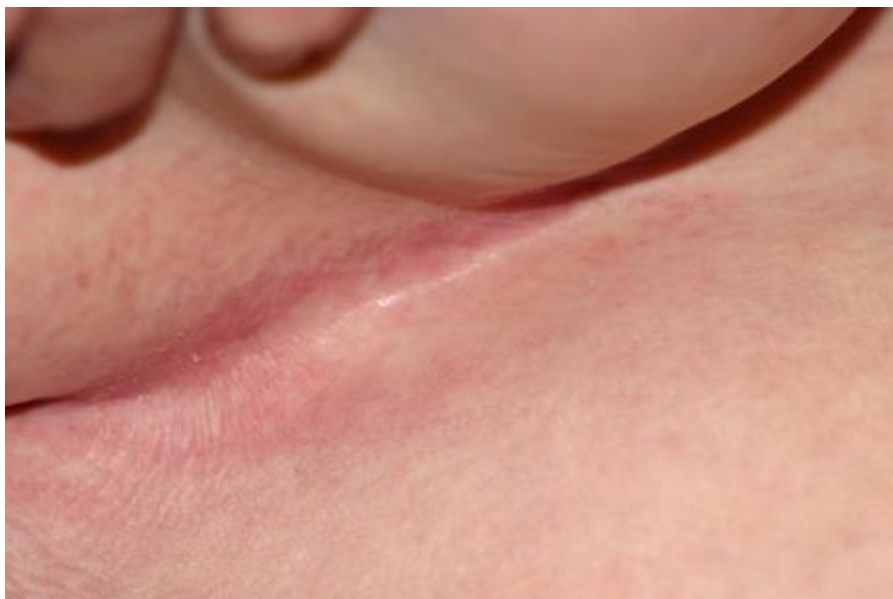

Very itchy trunk and thumbcleft in 10 year old. No improvement with malathion but gets better in 24 hours with permethrin



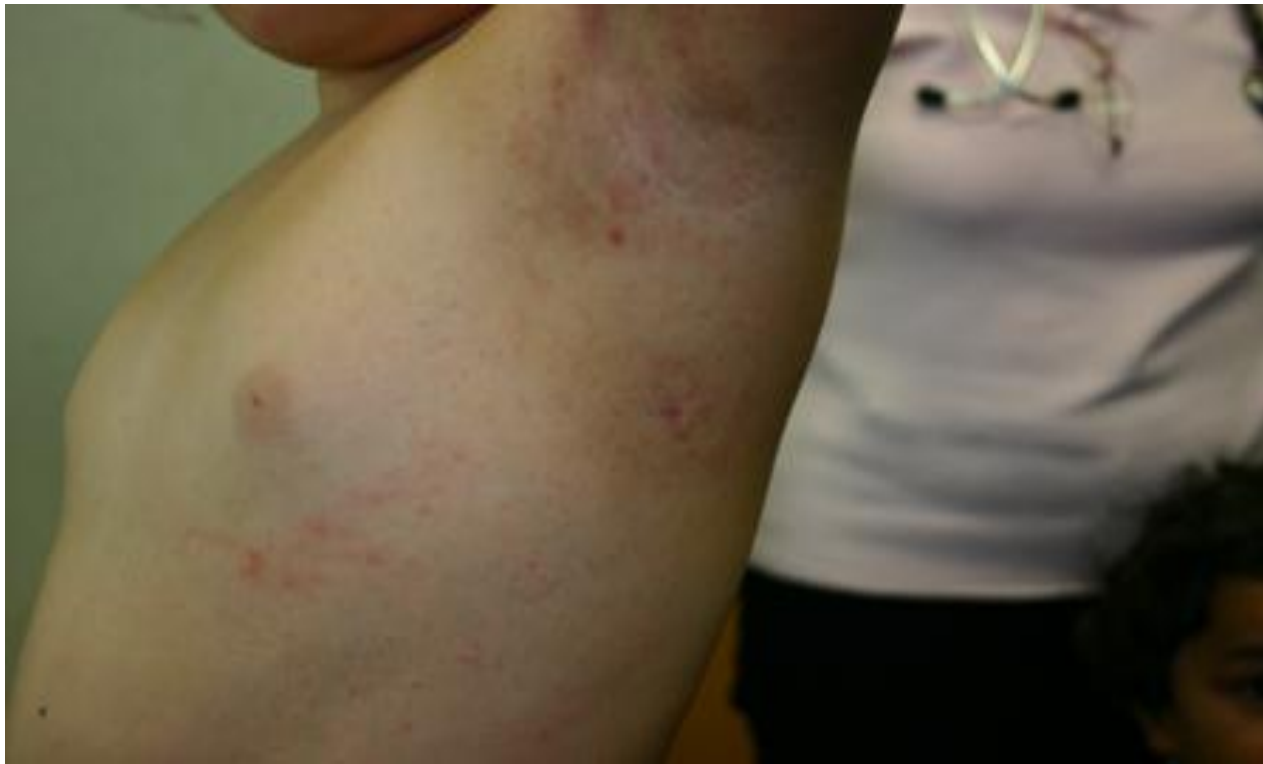

Circular rash on trunk preceding the next rash/slide. Very itchy note the peripheral scale



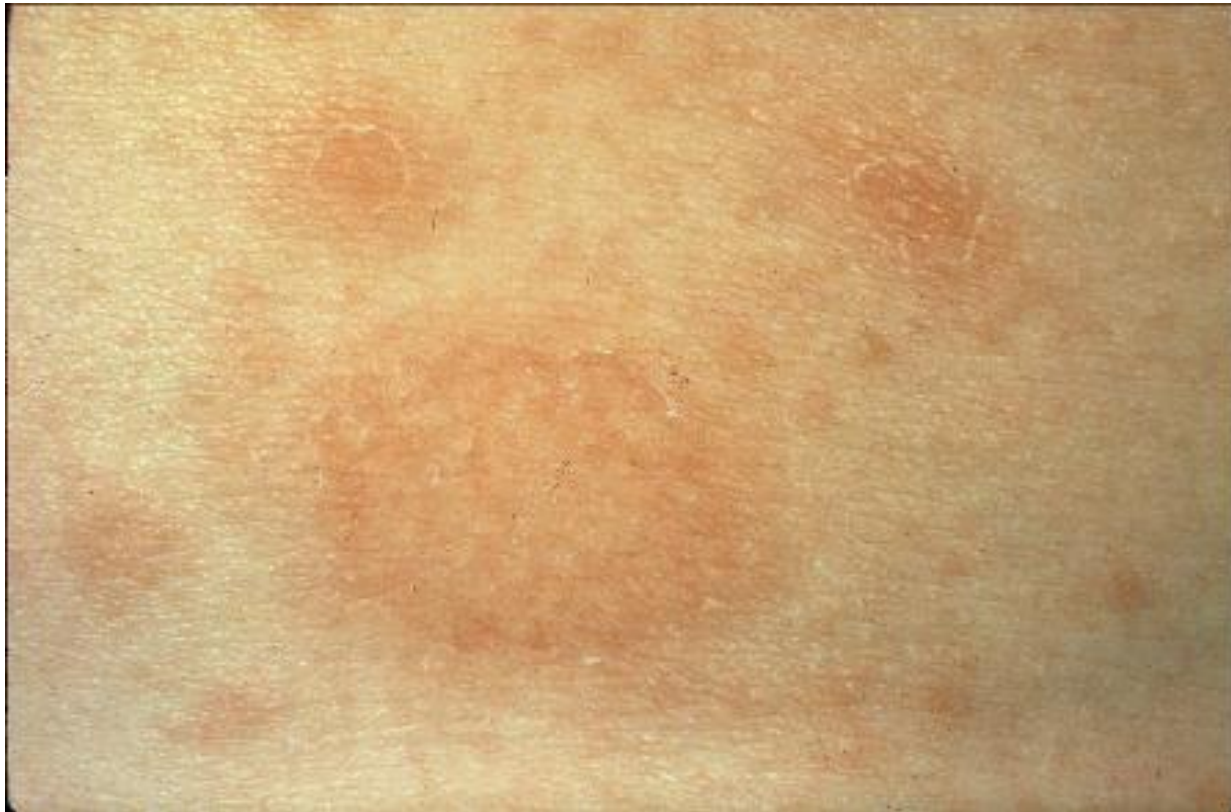

Xmas tree oval lesions on trunk



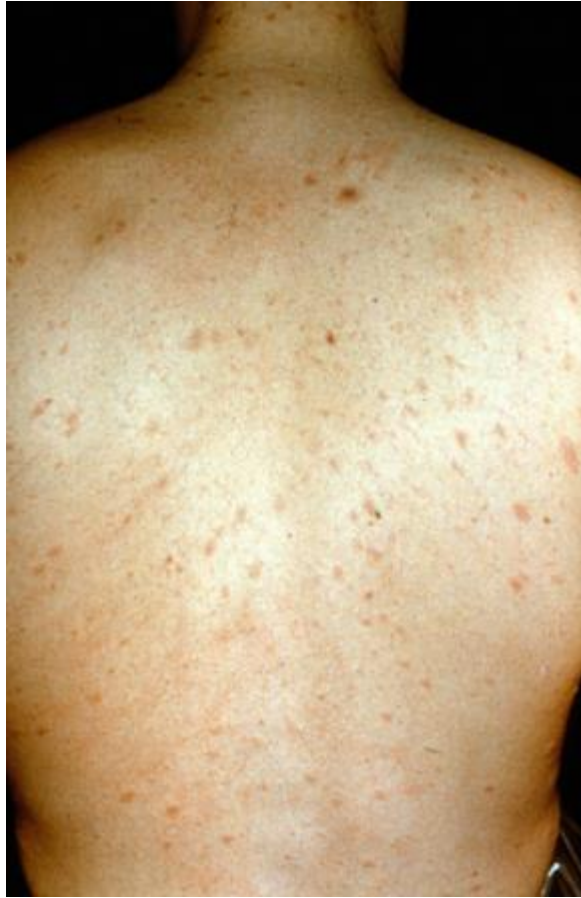

Painful lesion on lip



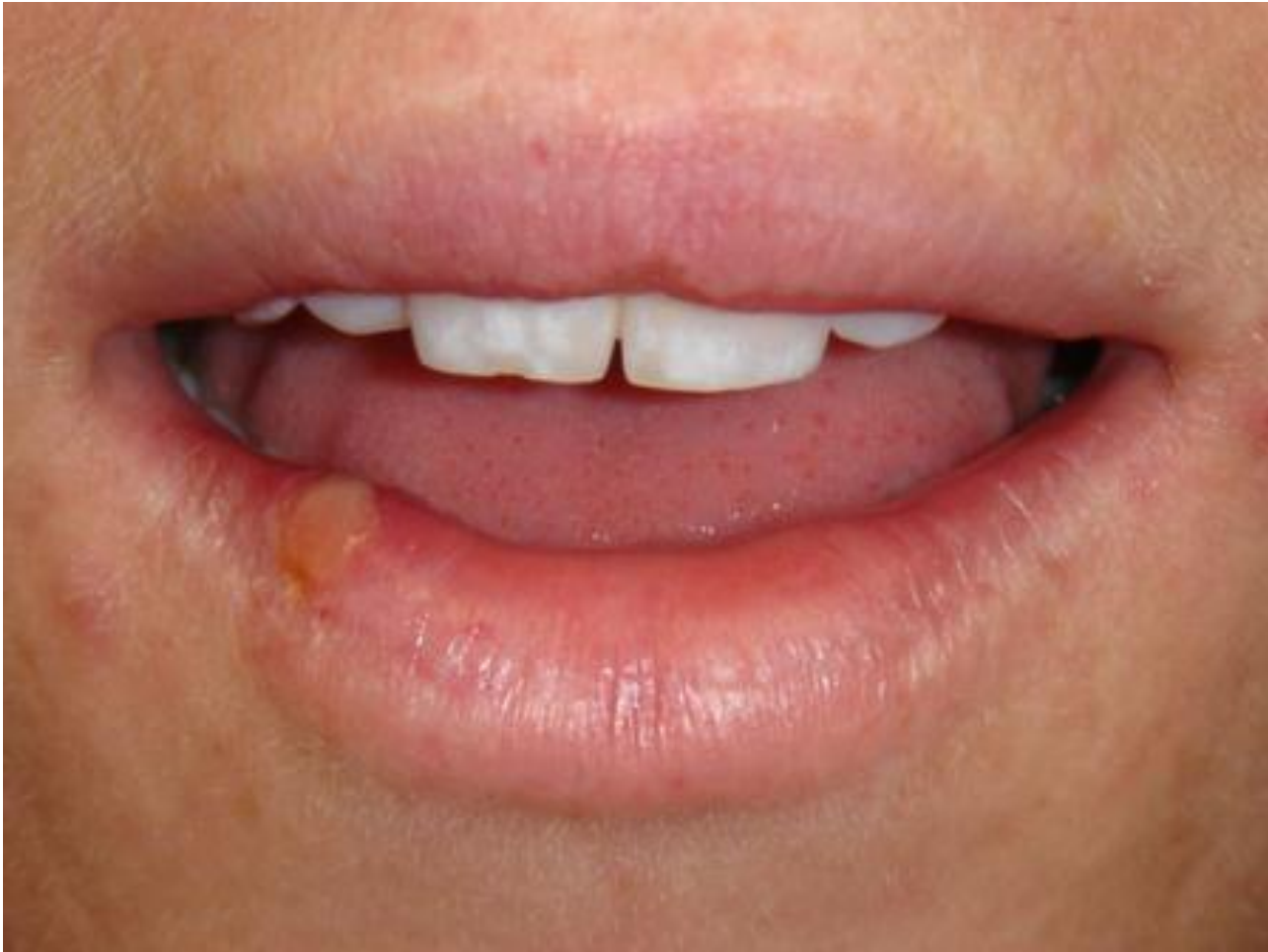

Mildly painful lesions on thigh

