



Dr Bruce Sutherland

General Practitioner, Warkworth

Performing Vasectomies - Concurrent Workshop Repeated

Thursday, 09 June 2011

Start 8:30am

Duration: 120mins

Sigma

Start 11:30am

Duration: 120mins

Sigma



VASECTOMY

Dr Bruce Sutherland



Overview

- Embryology
- Anatomy
- Procedure
- Pre Op consultation
- Post Op care
- Pitfalls



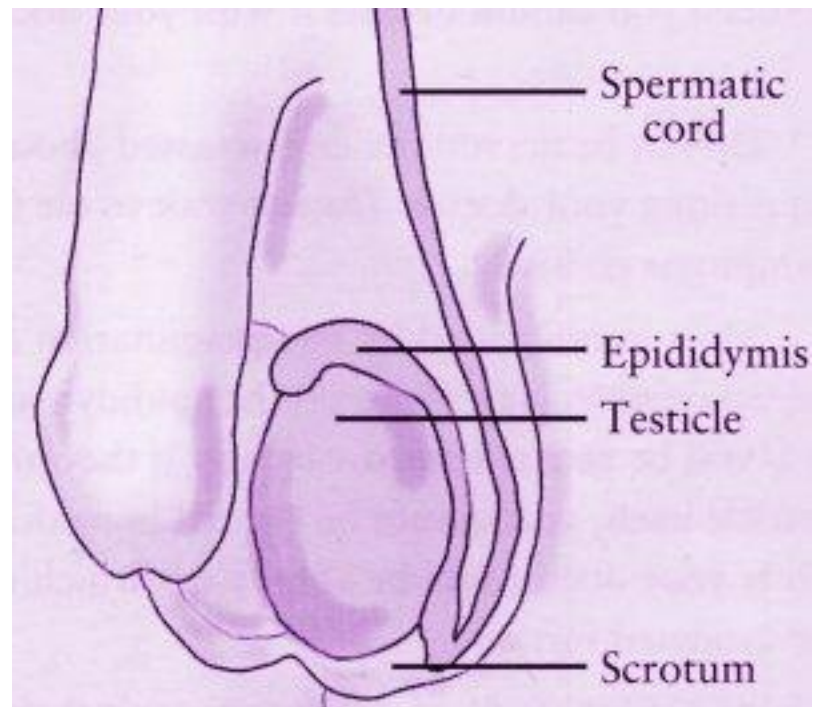

EMBRYOLOGY



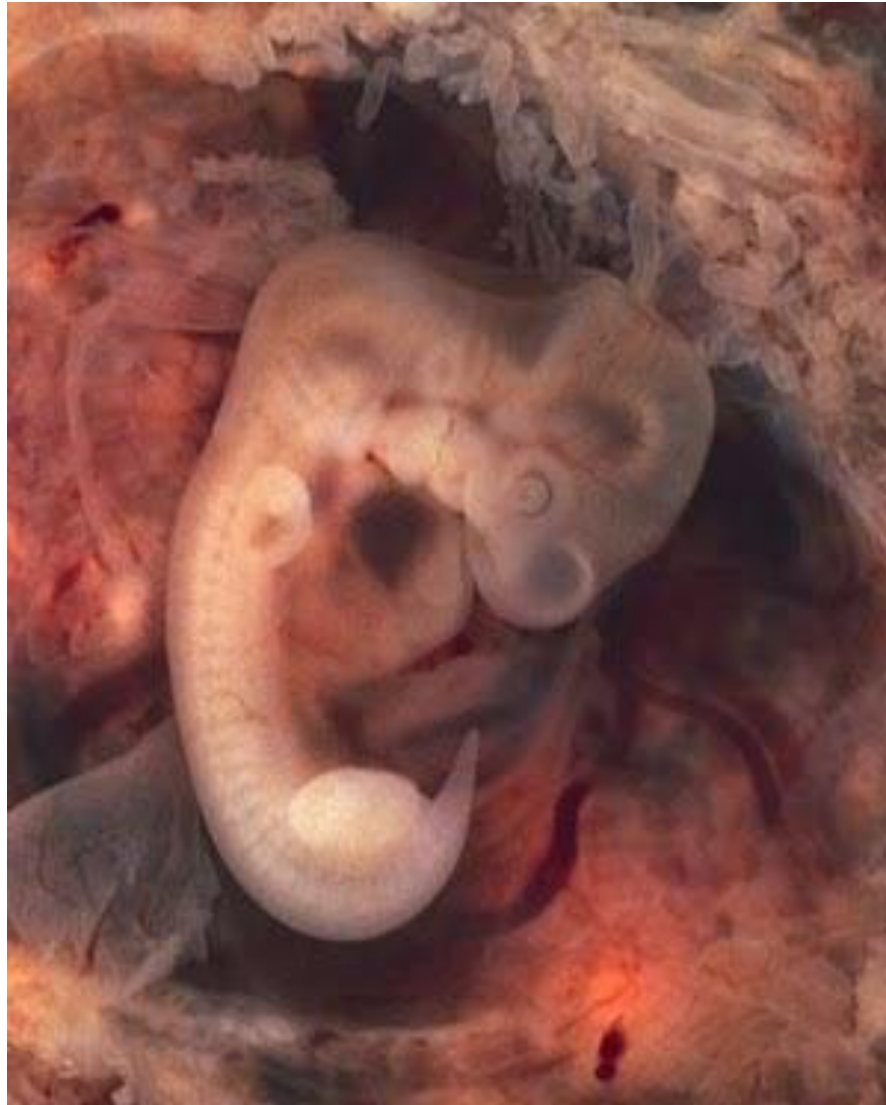

Fetus at age 7 weeks

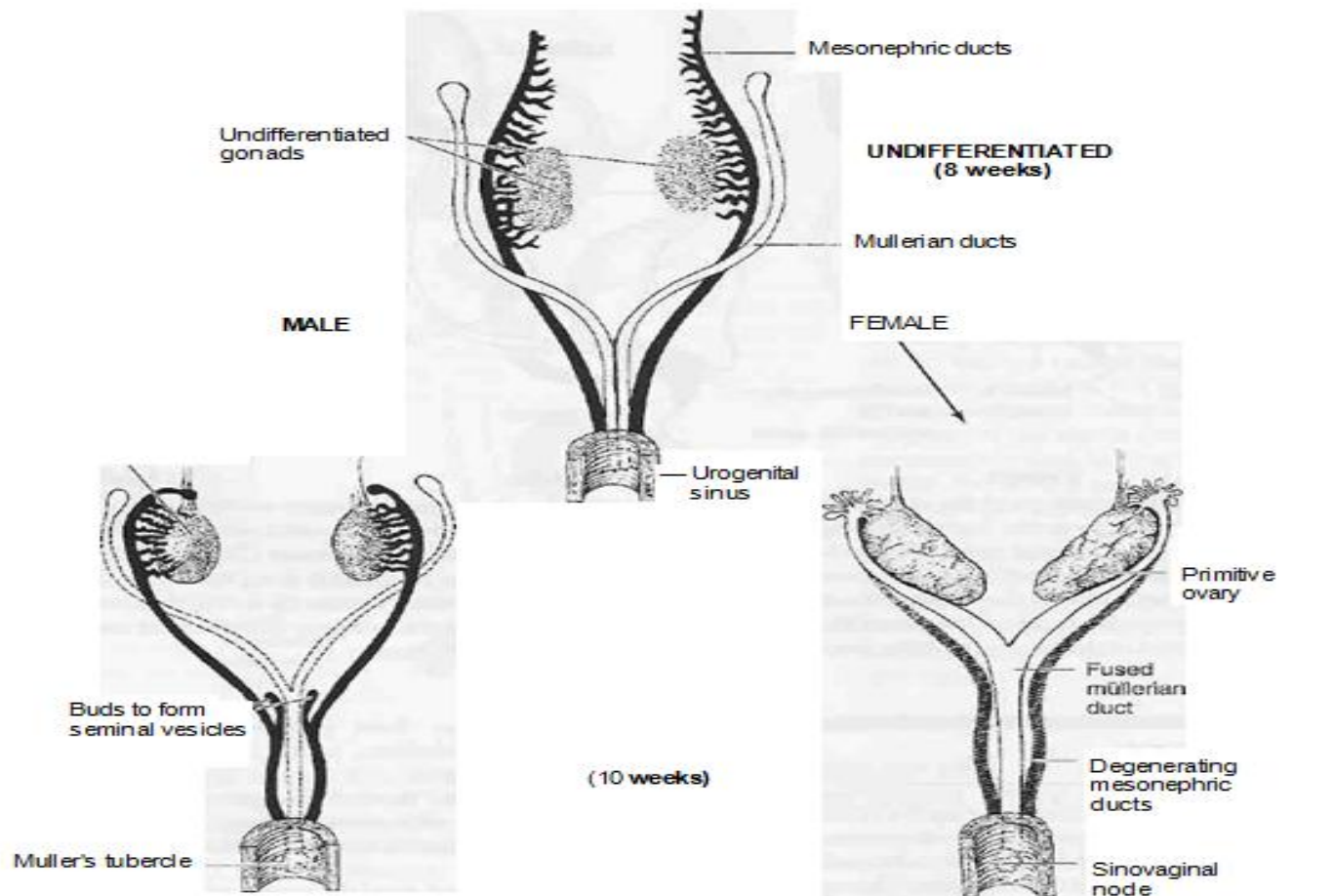

Fig. 20 - Descent of the testis
ca. 2 months

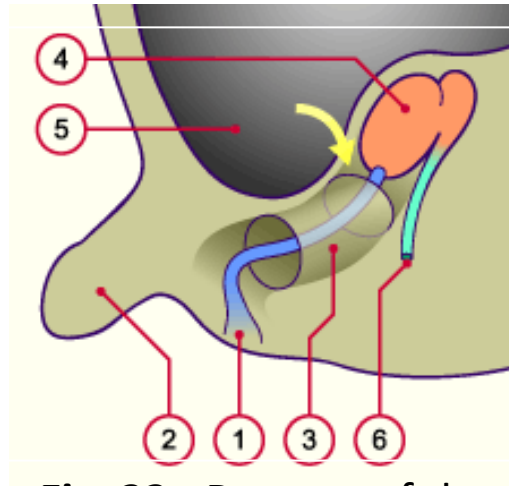

Fig. 22 - Descent of the testis
ca. 7 months

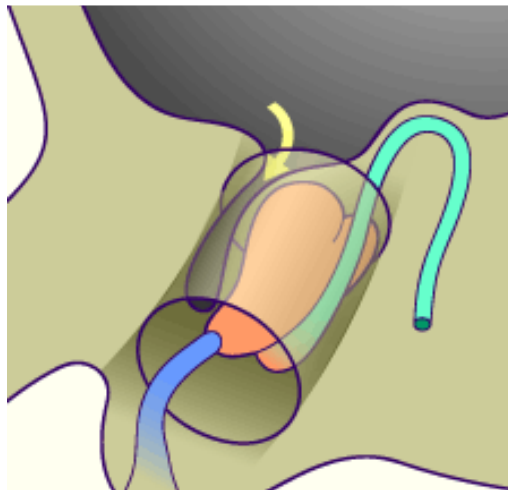

Fig. 21 - Descent of the testis
ca. 3 months

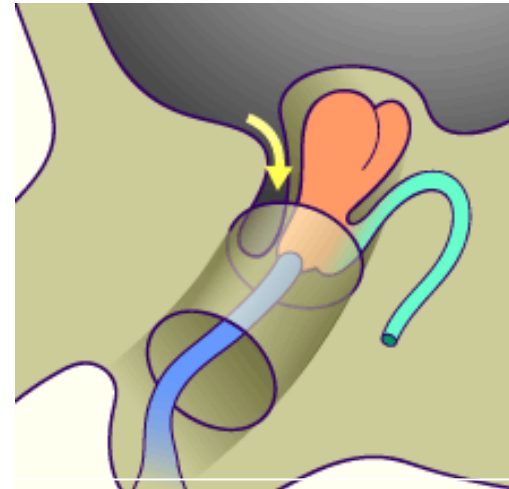

Fig. 23 - Descent of the testis
ca. 9 months



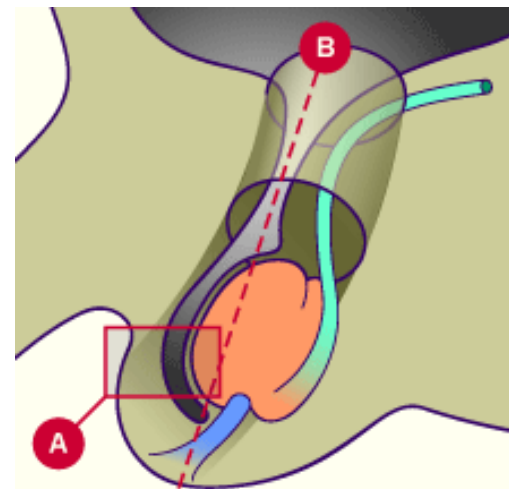

Section through the
scrotum
at the time of birth
according to A



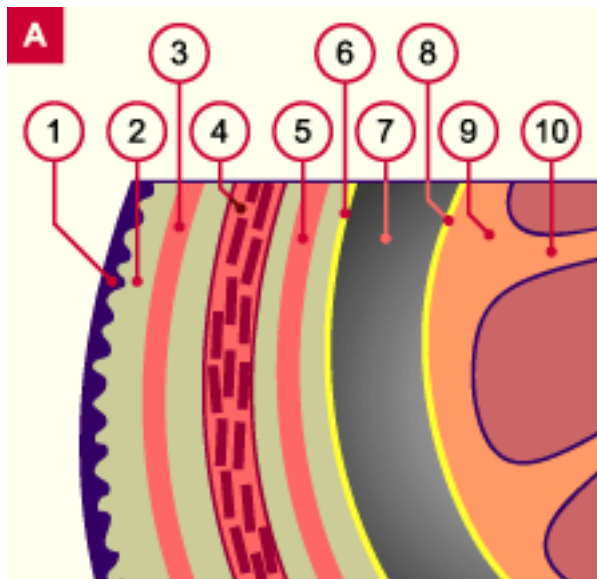

1. Epidermis
2. Dermis (tunica dartos)
3. External spermatic fascia
4. Musculus cremaster
5. Internal spermatic fascia
6. Parietal lamina of the tunica vaginalis
7. Virtual cavity between the two layers of the tunica vaginalis
8. Visceral lamina of the tunica vaginalis
9. Tunica albuginea
10. Interlobular septum of the test



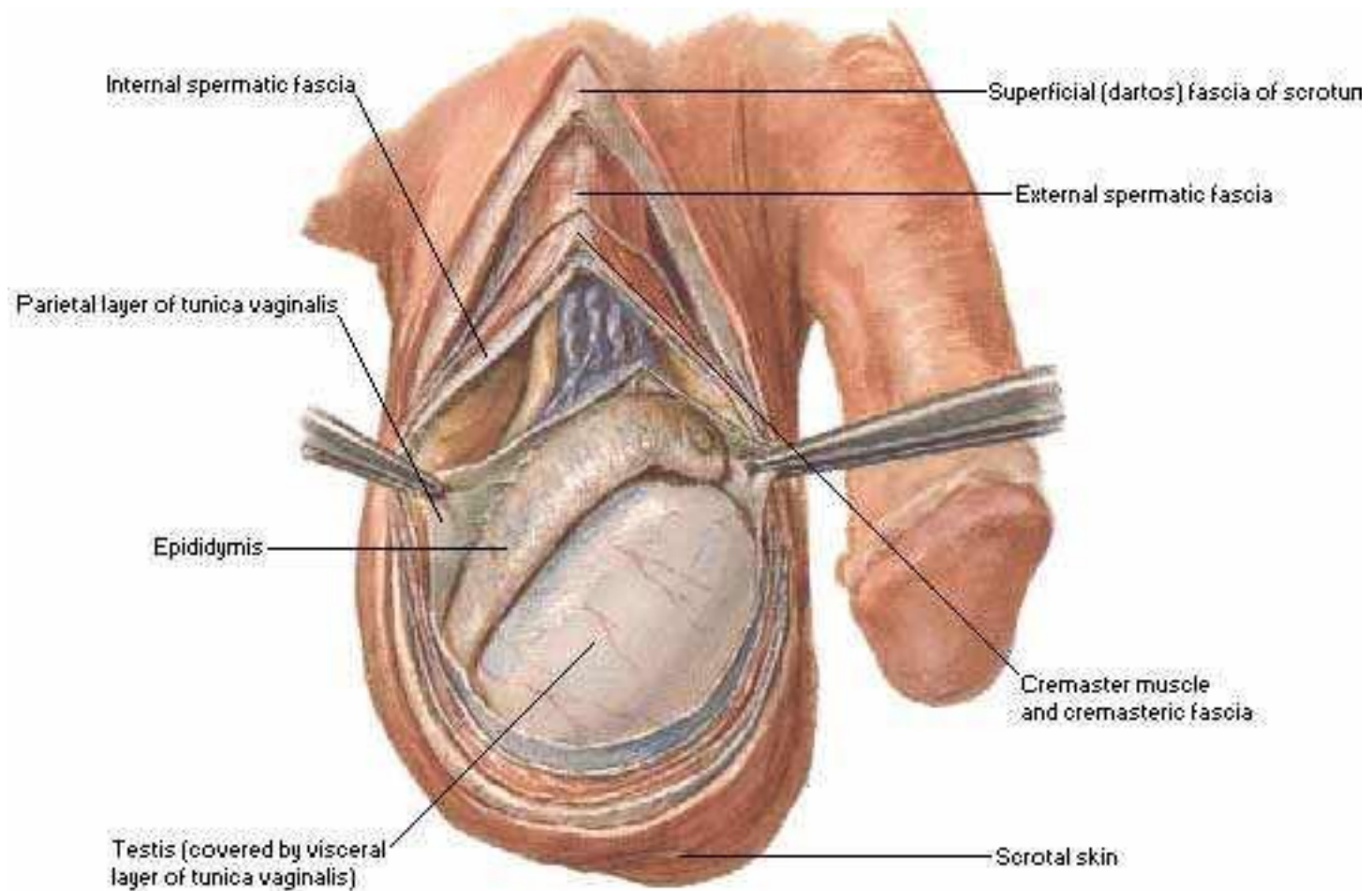

EXTERNAL
ABDOMINAL
RING

ACCESSORY
SLIP OF
ORIGIN OF
CREMASTER
MUSCLE

SPERMATIC
CORD

CREMASTER
MUSCLE

SEPTUM OF
SCROTUM

DARTOS

SCROTUM

RAPHE

VAS
DEFERENS

SPERMATIC
ARTERY

NERVE FILAMENTS
OF SPERMATIC
PLEXUS

DEFERENTIAL
ARTERY

INFUNDIBULIFORM
FASCIA

SPERMATIC
PLEXUS

EPIDIDYMIS
PARIETAL
LAYER OF
TUNICA
VAGINALIS

TESTICLE









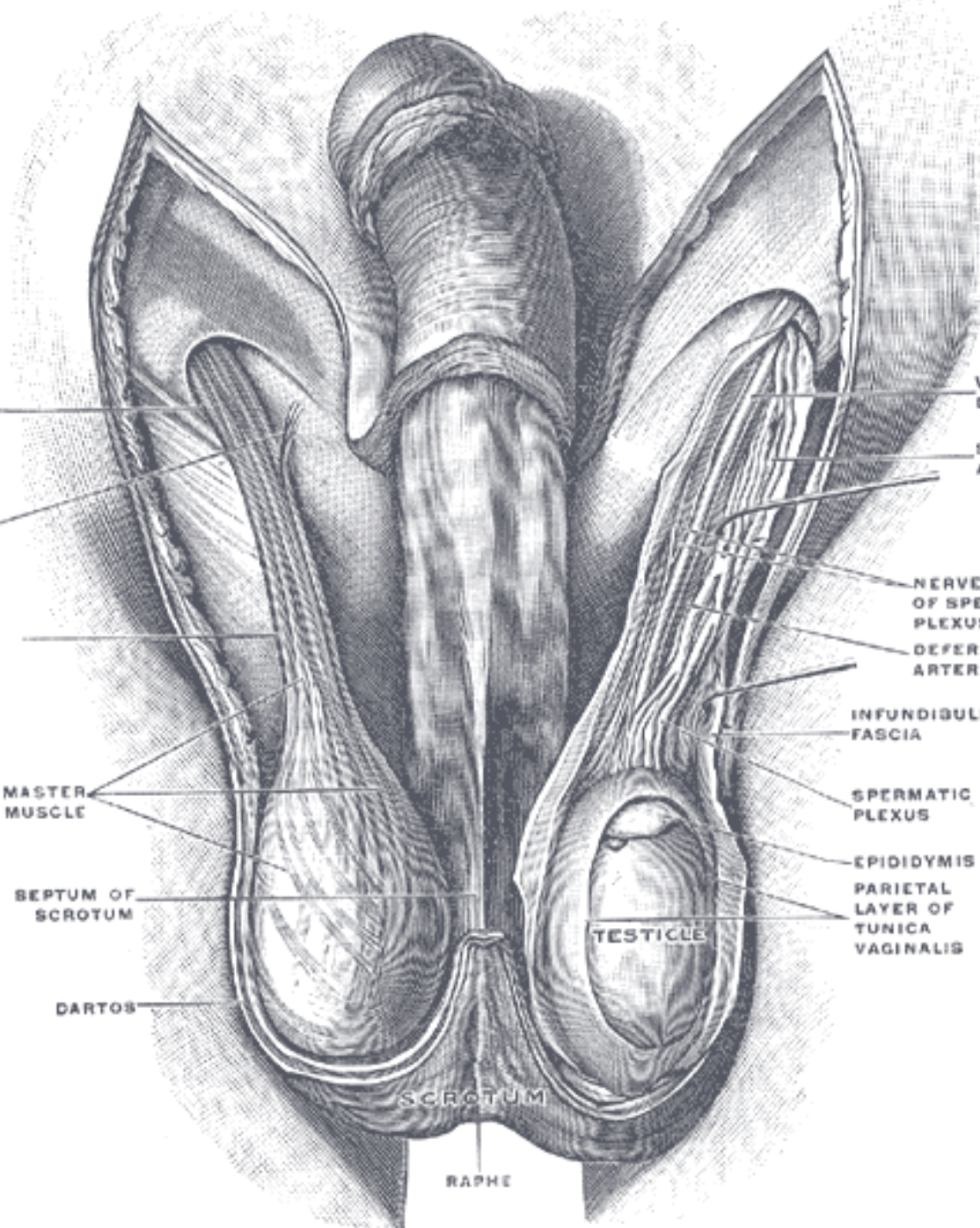

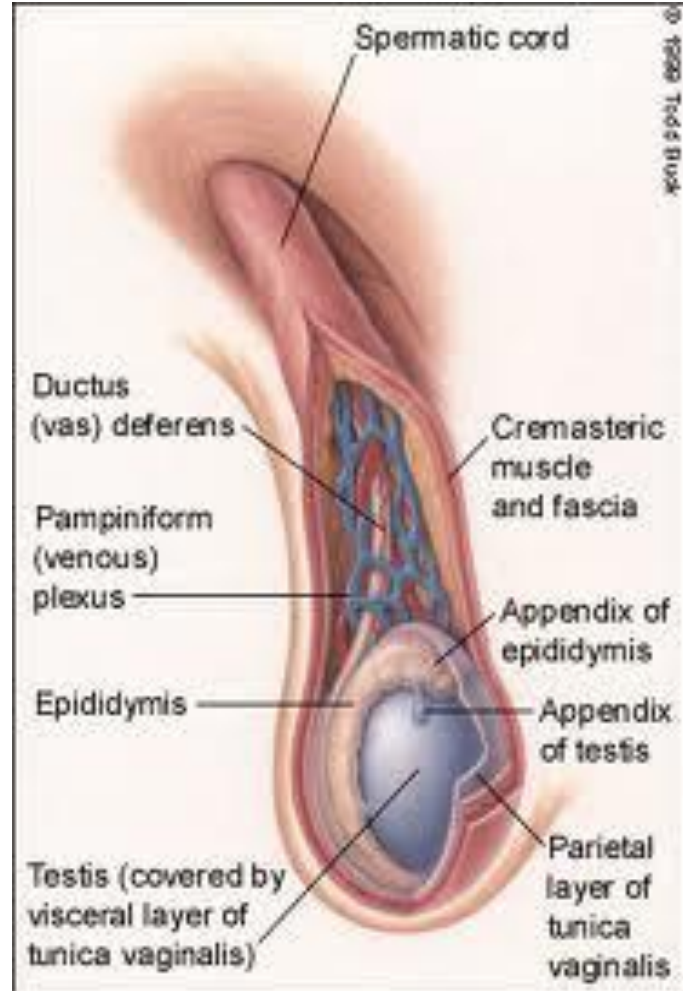

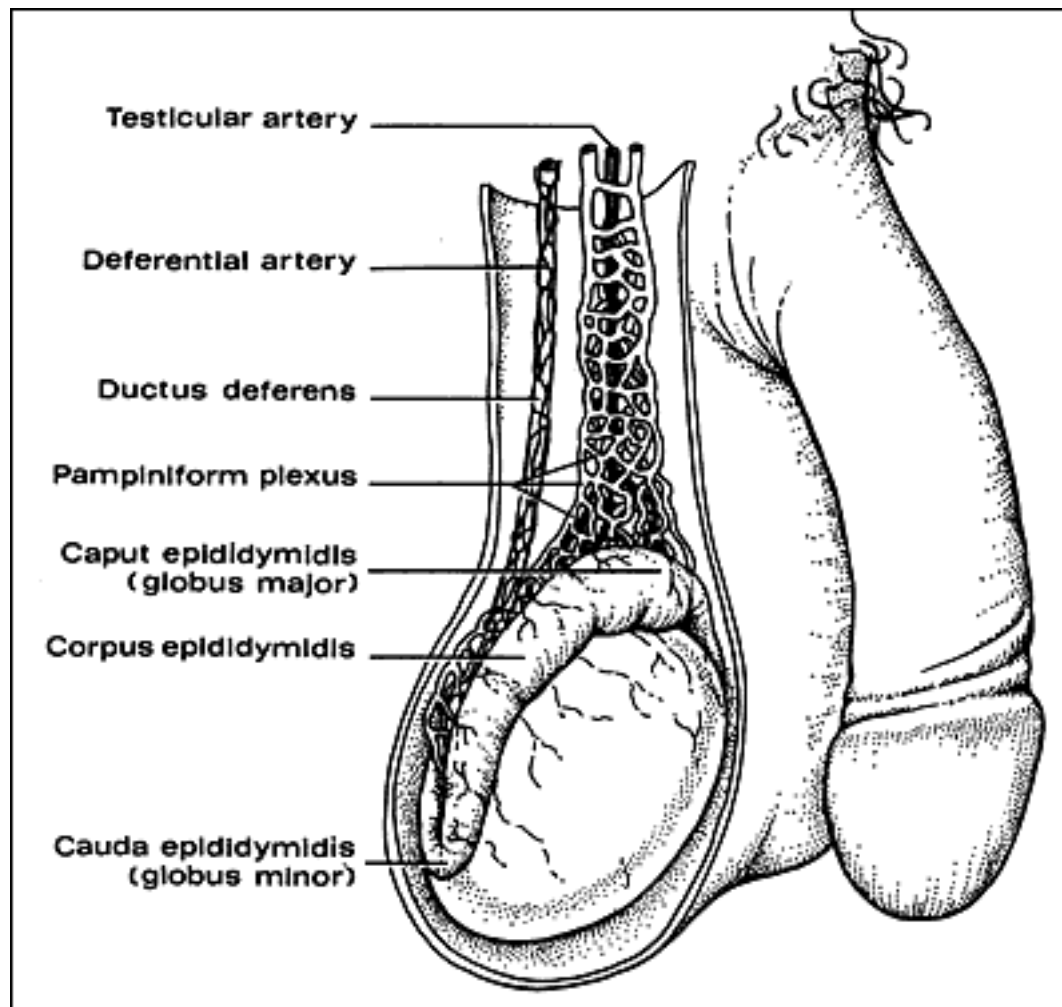

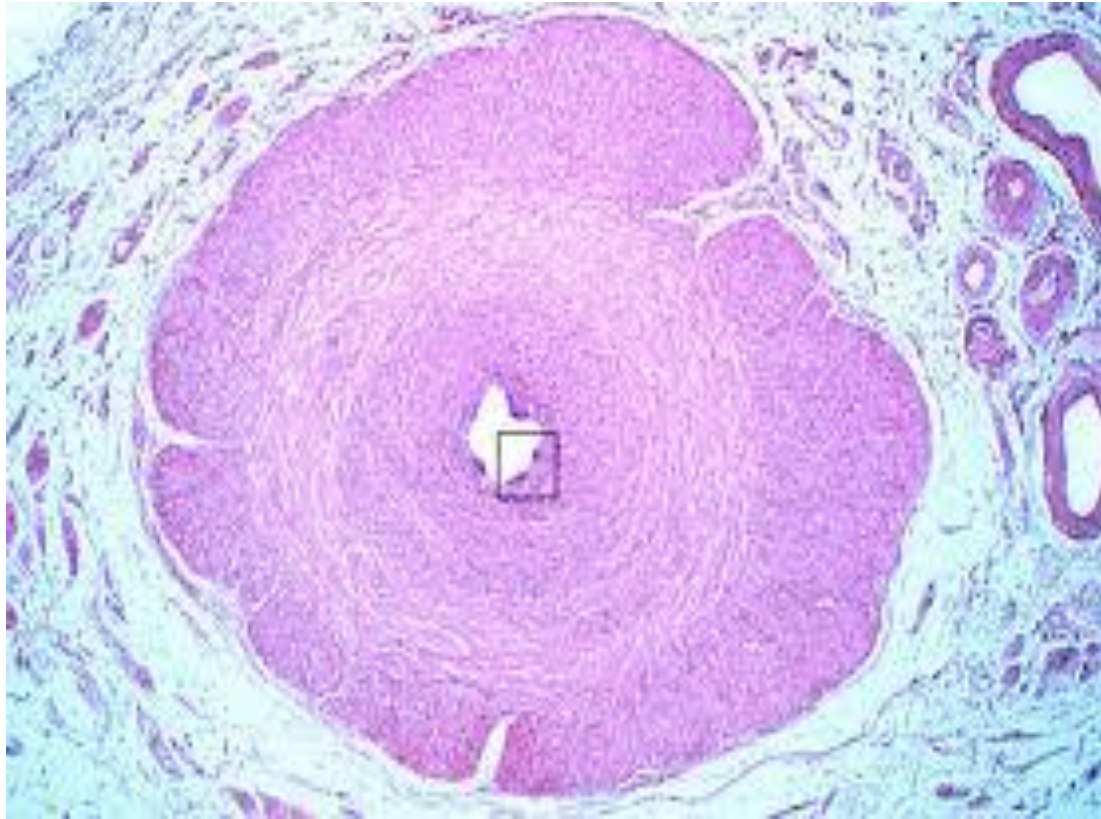

Histology vas deferens

Lumen, stereocilia, columnar epithelium, middle circular and inner and outer longitudinal muscle

Procedure

- Consent

I, consent to the operation of bilateral vasectomy.

The risks and complications of the procedure have been explained to me and I understand that I am welcome to ask for more information if I wish.

I understand that I need to continue with alternative contraception until the sperm samples are deemed clear.

I understand that the failure rate is 1 : 200. This reduces to 1 : 2000 after 3 months of clear sperm samples.

SIGNED: _____

WITNESSED: _____

Dr Bruce Sutherland

DATE:

Procedure

- Consent
- Equipment





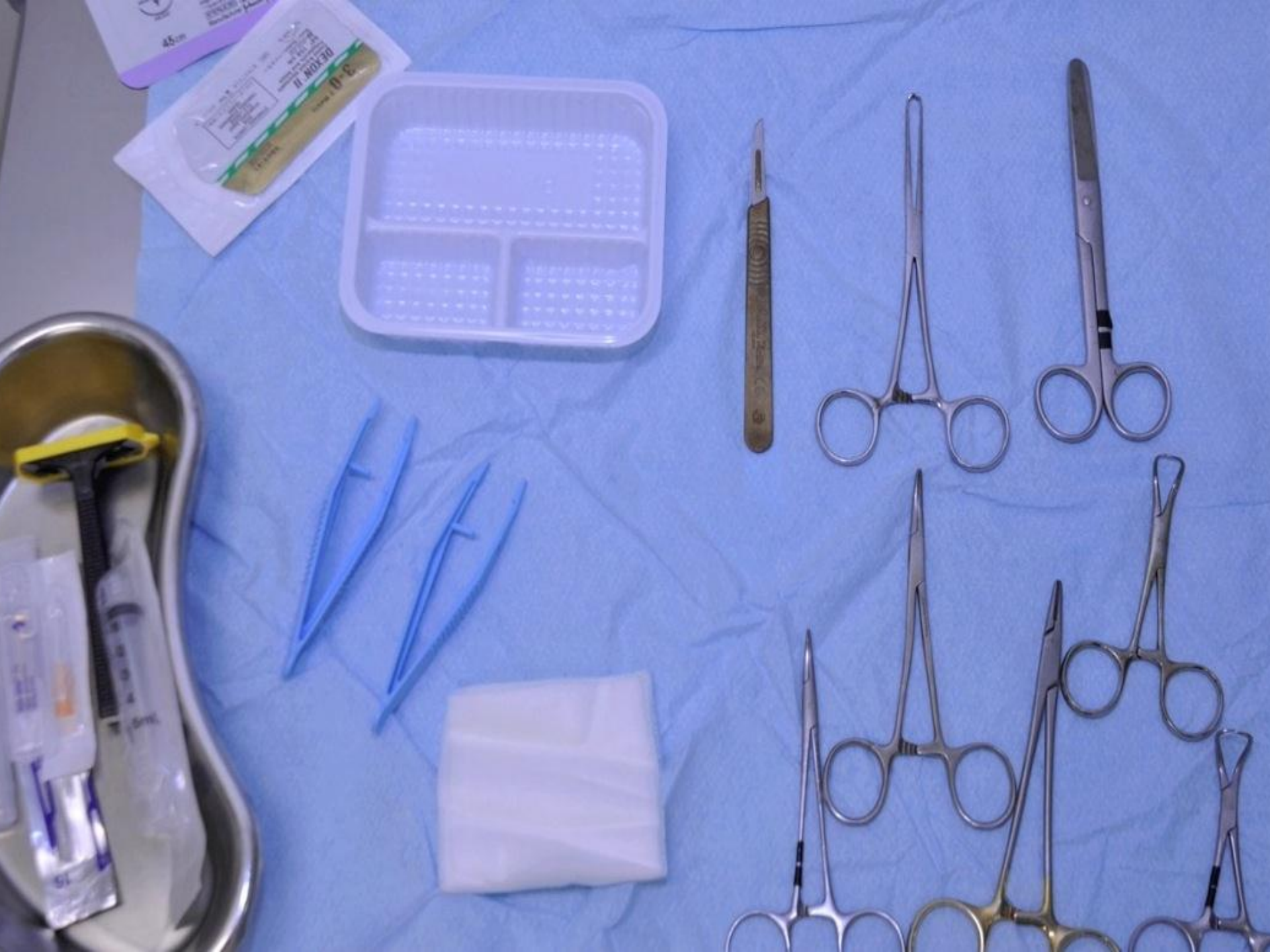

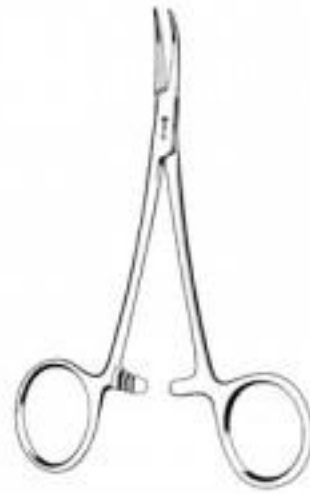

Inside dimensions of clamp:
3.0 mm, 3.5 mm, or 4.0 mm





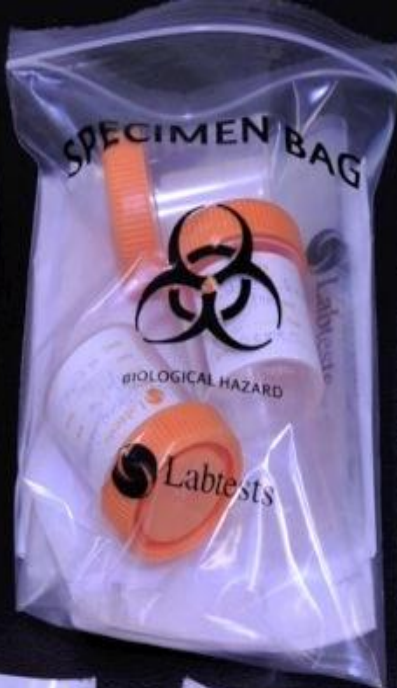

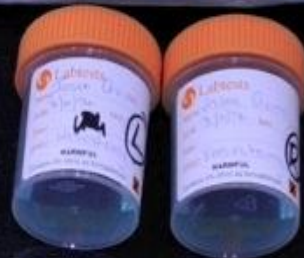

Procedure

- Consent
- Equipment
- Video
- [VTS 01 1.VOB](#)
- <http://www.ameditech.com/vasectomy/index.php>



Moyea Software

Pre Op Consultation

- Age
- Family size and age
- Contraception
- Implications of Sterilization
- Reversibility 60%
- Procedure

Pre Op Consultation

- Age
- Family size and age
- Contraception
- Implications of Sterilization
- Reversibility 60%
- Procedure



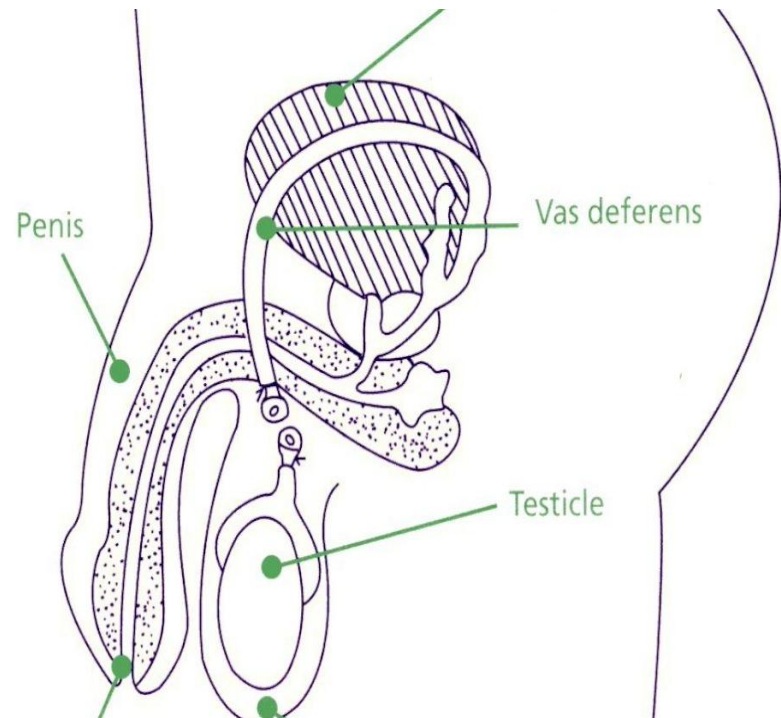

Pre Op Consultation

- Age
- Family size and age
- Contraception
- Implications of Sterilization
- Reversibility 60%
- Procedure
- Failure rate 1:200 -1:2000

Pre Op Consultation

- Age
- Family size and age
- Contraception
- Implications of Sterilization
- Reversibility 60%
- Procedure
- Failure rate 1:200 -1:2000
- Sperm storage/ICSE

Pre Op Consultation

- Age
- Family size and age
- Contraception
- Implications of Sterilization
- Reversibility 60%
- Procedure
- Failure rate 1:200 -1:2000
- Sperm storage/ICSE
- Complications
 - bruising
 - infection
 - sperm granuloma 1:150
 - ache 2w
 - chronic pain
 - cancer

Pre Op Consultation

- Age
- Family size and age
- Contraception
- Implications of Sterilization
- Reversibility 60%
- Procedure
- Failure rate 1:200 -1:2000
- Sperm storage/ICSE
- Complications
 - bruising
 - infection
 - sperm granuloma 1:150
 - ache 2w
 - chronic pain
 - cancer
- Previous surgery

Pre Op Consultation

- Age
- Family size and age
- Contraception
- Implications of Sterilization
- Reversibility 60%
- Procedure
- Failure rate 1:200 -1:2000
- Sperm storage/ICSE
- Complications
 - bruising
 - infection
 - sperm granuloma 1:150
 - ache 2w
 - chronic pain
 - cancer
- Previous surgery
- Examination
 - unilateral vas 0.3%

Post Op

- Pressure and ice. Rest
- No sport/sex for 1w
- ?Histology
- Follow up sperm testing
 - x2 at 3m 2w apart
 - 16 -20 ejaculates
 - compliance 75%

Pitfalls

- Patient Selection
- Preoperative pain
 - Phantom orchalgia = T10-L1 radicular pain
- Post vasectomy pain (>6m). 6%
 - nerve entrapment(interposition/haematoma)
 - chronic pain syndromes

Pitfalls

- Testicular artery division
- Failure – In the UK vasectomy is the most litigated surgical procedure.
 - ? Paternity testing
 - temporary appearance of sperm at 12m 1:165
 - pregnancy rate at 12m 1:2900